

**Faculty of Dental Sciences,
Dharamsinh Desai University, Nadiad.**





DR. H.M. DESAI ORAL CANCER TREATMENT CENTRE



DEPT. OF ORAL & MAXILLOFACIAL SURGERY
FDS, DDU, NADIAD.

ORAL & MAXILLOFACIAL
SURGERY

**ESTABLISHMENT OF
DEPARTMENT
OF ORAL & MAXILLOFACIAL
SURGERY
FACULTY OF DENTAL SCIENCE
DHARMSINH DESAI UNIVERSITY
NADIAD**

2005



Dr H M Desai Oral Cancer Treatment Center
Department of Oral and Maxillofacial Surgery
Faculty of Dental Science
Dharmsinh Desai University, Nadiad-380071



PATIENT RECORD OF CANCEROUS AND PRECANCEROUS LESIONS



Dr H M Desai Oral Cancer Treatment Center
Department of Oral and Maxillofacial Surgery
Faculty of Dental Science
Dharmsinh Desai University, Nadiad-380071



1	124242	MANGAL PATEL	09/01/2013
2	SRC 19127	BANUBIBU PATHAN	30/01/2013
3	SRC 19120	SAIYAD SHAIKH	04/12/2013
4	121781	VIKRAM MEER	05/12/2013
5	121194	PRATAP JADAV	11/12/2013
6	116679	VIKRAM PARMAR	12/12/2013
7	121819	RAJENDRA JADAV	18/12/2013
8	SRC 19723	BALVANT B PATEL	10/01/2014
9	SRC 19632	GULMOHMAD KHALIFA	03/01/2014
10	SRC 20010	RAMESH PATEL	03/02/2014
11	SRC 20263	UDSHINH RAVAL	19/02/2014
12	128386	MANGANSINH PARMAR	08/03/2014
13	130360	RAVINDRA BHARIYA	31/03/2014
14	128358	MADHUBEN PARMAR	12/04/2014
15	129559	ARBANAN B ODERA	23/04/2014
16	129657	KAPILA PARMAR	28/04/2014
17	SRC 21224	NANDA A ZALA	17/05/2014
18	134325	MAFAT R PARMAR	15/05/2014
19	SRC 21358	SUJALBEN RAMOJI	28/05/2014
20	135749	MACHI NANDITA	03/06/2014



Dr H M Desai Oral Cancer Treatment Center
Department of Oral and Maxillofacial Surgery
Faculty of Dental Science
Dharmsinh Desai University, Nadiad-380071



21	129222	SANJAY SHAH	05/07/2014
22	136441	RAJENDRA PATEL	09/07/2014
23	136333	SANJAY PARMAR	09/07/2014
24	1250250	RIZWAN VOHRA	24/02/2014
25	127608	RAMESH PARMAR	26/02/2014
26	127585	DINESH CHAUHAN	26/02/2014
27	128268	MANISH PATEL	07/03/2014
28	132242	VINODBHAI PRAJAPATI	24/04/2014
29	132289	VINOD TALPADA	23/04/2014
30	132489	TULSI KHATRI	24/04/2014
31	132480	KANUBHAI PRAJAPATI	24/04/2014
32	130681	DWARKESH BAROT	24/04/2014
33	132288	BABU PRAJAPATI	24/04/2014
34	129238	IRFAN VOHRA	25/04/2014
35	132522	ASHOK CHAUDRI	25/05/2014
36	132523	SACHIN BHRAHBHAT	25/04/2014
37	132363	VISABHAI PATEL	26/04/2014
38	134321	RAJUBHAI ROHIT	19/05/2014
39	134602	AYUBIYA BELIM	20/05/2014
40	135155	RAMILA VAGHELA	27/05/2014



Dr H M Desai Oral Cancer Treatment Center
Department of Oral and Maxillofacial Surgery
Faculty of Dental Science
Dharmsinh Desai University, Nadiad-380071



41	135121	NIRAV M PATEL	02/06/2014
42	136561	HEMLATA SOLANKI	16/06/2014
43	136939	PRAKASH PARMAR	16/06/2014
44	136231	KIRAN JADAV	14/07/2014
45	139691	RAJU SHINDE	15/07/2014
46	139658	PRAVIN DHABHI	15/07/2014
47	139843	ANKIT DABHI	15/07/2014
48	140379	PRAKASHBHAJI PATEL	22/07/2014
49	141018	GORDHAN BARAIYA	01/08/2014
50	141846	FIROZMIYA ALEK	12/08/2014
51	140928	SAKUBEN THAKOR	31/07/2014
52	140460	ISMAIL V ALAD	23/07/2014
53	140403	CHIRAG SHRIMALI	25/07/2014
54	142722	BHIKABHAI SODHAPURA	25/08/2014
55	142799	DAHIBEN SOLANKI	25/08/2014
56	134789	NATUBHAI MAKWANA	01/07/2014
57	143086	RAJENDRA SOLANKI	26/08/2014
58	143960	DAHIBEN S PADHIYAR	04/09/2014
59	SRC 22179	SHARDABEN PARMAR	05/09/2014
60	144732	PARESH CHAUHAN	15/09/2014



Dr H M Desai Oral Cancer Treatment Center
Department of Oral and Maxillofacial Surgery
Faculty of Dental Science
Dharmsinh Desai University, Nadiad-380071



61	SRC 22518	JAYANTI VALAND	22/09/2014
62	145118	MUNAFBHAI VOHRA	25/09/2014
63	145138	SANTAKBEN J SODHA	25/09/2014
64	145662	SALMA DIWAN	25/09/2014
65	145349	KAILASH NAIK	22/09/2014
66	145554	DIMPLE PURIYA	26/09/2014
67	145724	CHANDRAKANT PATEL	29/09/2014
68	SRC 22666	PUNJI C PARMAR	29/09/2014
69	SRC 22597	NIRUBEN DABHI	30/09/2014
70	146227	KANTABEN SODHA	04/10/2014
71	146429	NATWARBHAI KAPATEL	08/10/2014
72	SRC 22806	PRAVINABEN DARJI	17/10/2014
73	SRC 22835	KANKA H KANT	29/10/2014
74	148444	RAKESH KACHIYA	12/11/2014
75	154486	BIKHABHAI SODHA	02/01/2015
76	154266	KALAVATI MANE	16/01/2015
77	154153	BHANU PATEL	24/01/2015
78	155186	PARBAT CHAUHAN	25/01/2015
79	155475	RAJEN SOLANKI	30/01/2015
80	155747	ASHOK DABHI	04/02/2015



Department of Oral and Maxillofacial Surgery
Dr H M Desai Oral Cancer Treatment Center
Faculty of Dental Science
Dharmsinh Desai University, Nadiad-380071



81	157351	PUSHPAK R PATEL	24/02/2015
82	157547	YUSUF KHAN	26/02/2015
83	158012	JIVABHAI S BHARWAD	03/03/2015
84	SRC 24054	VALIBEN MAKWANA	11/03/2015
85	153281	MADHUBEN TALAPADA	18/03/2015
86	159272	ANISHABN PATHAN	18/03/2015
87	159636	PARESH ZALA	23/03/2015
88	160118	KANUBHAI MISTRY	25/03/2015
89	160286	JAYESH MISTRY	27/03/2015
90	160447	ASHRAF MALEK	30/03/2015
91	160524	IMRAN HAJINA	30/03/2015
92	SRC 2390	BEBY PARMAR	06/04/2015
93	161018	SURESH PRAJAPATI	07/04/2015
94	161250	MEENA THAKOR	09/04/2015
95	SRC 24604	RANCHOD PARMAR	18/05/2015
96	168563	JAYESH SHAH	08/06/2015
97	168374	BUDHA GOHEL	08/06/2015
98	SRC 23123	HASMUKH PATEL	09/06/2015
99	168927	HARMANGIRI GAJIWAL	11/06/2015
100	SRC 24217	ISHWAR PARMAR	13/06/2015



Department of Oral and Maxillofacial Surgery
Dr H M Desai Oral Cancer Treatment Center
Faculty of Dental Science
Dharmsinh Desai University, Nadiad-380071



101	168373	DINESH PRAJAPATI	13/06/2015
102	143284	VISHNU PATEL	16/06/2015
103	170813	LAXMAN ZALA	22/06/2015
104	171447	JATIN RAICHURA	29/06/2015
105	170883	BALUBEN PARMAR	29/06/2015
106	172300	ASHOK SHETH	08/07/2015
107	145724	CHANDRAKANT PATEL	11/07/2015
108	173044	SALMABANU MIYANI	16/07/2015
109	173092	KAUSHIK PATEL	16/07/2015
110	173284	BHANUBHAI CHAUHAN	20/07/2015
111	173882	MEHMOOD MIYA VOHRA	27/07/2015
112	174091	KANIBHAI RAWAL	29/07/2015
113	174957	MEHMOOD BELIM	07/08/2015
114	174590	SAVITA RATHOD	09/08/2015
115	175427	SABA PARMAR	12/08/2015
116	177259	WASIM SHAIKH	08/09/2015
117	177383	SHRINIBEN VOHRA	08/09/2015
118	177618	NARENDRA PURABIA	10/09/2015
119	SRC 26117	NANDABEN SOLANKI	10/09/2015
120	177702	JAYESH VAGHELA	15/09/2015



Department of Oral and Maxillofacial Surgery
Dr H M Desai Oral Cancer Treatment Center
Faculty of Dental Science
Dharm Singh Desai University, Nadiad-380071



121	171341	ZUBER SHERVAL	29/09/2015
122	178887	GANPAT RATHOD	29/09/2015
123	SRC 26319	LALU MAHARAJ	30/09/2015
124	179496	AMU BHIL	03/10/2015
125	179599	DESAI F PARMAR	05/10/2015
126	SRC 26546	SARDABEN ZALA	08/10/2015
127	180316	KISHOR PARMAR	13/10/2015
128	180883	MOHMAD DHABHI	20/10/2015
129	181098	VINOD HARIJAN	23/10/2015
130	181097	NARESH CHUNARA	23/10/2015
131	SRC 26748	SURESH M PATEL	27/10/2015
132	182102	BHUMIKA VAGHELA	06/11/2015
133	182515	LAKSHMI A TALPADA	19/11/2015
134	182663	CHANDU VAGHELA	20/11/2015
135	185850	RAMESH RATHOD	23/11/2015
136	186835	MANIBEN R SOLANKI	23/11/2015
137	186218	SHITAL CHAUHAN	27/11/2015
138	186193	SHARDA SINDHAV	27/11/2015
139	186479	DASHRAT SOLANKI	01/12/2015
140	SRC 26490	MANILAL RATHOD	01/12/2015



Department of Oral and Maxillofacial Surgery
Dr H M Desai Oral Cancer Treatment Center
Faculty of Dental Science
Dharmsinh Desai University, Nadiad-380071



141	186882	GOPAL CHAVDA	05/12/2015
142	187487	PRAMOD KAPATEL	12/12/2015
143	187601	ANKIT PARMAR	14/12/2015
144	SRC 27372	RAJU MAHIDA	15/12/2015
145	187788	DEEPAK VASAVA	15/12/2015
146	188033	BHUPENRA DEVAKIA	17/12/2015
147	188317	HIMMAT SODHA	21/12/2015
148	SRC 27491	KAMLA VAGHELA	23/12/2015
149	CV 91358	SURESH MAKWANA	28/12/2015
150	188708	FARIDA VOHRA	28/12/2015
151	188800	RAKESH PARMAR	28/12/2015
152	188701	ABULRAHIM ALAD	28/12/2015
153	189316	KISHORBHAI PARMAR	3/1/2016
154	189318	SHEETALBEN CHAUHAN	18/1/1016
155	189433	BHUPENDRA DEVAKIYA	4/2/2016
156	191752	DILIP MAHIDA	10/2/2016
157	192237	JASH VALAND	19/2/2016
158	192877	FIROZBHAI VOHRA	25/2/2016
159	192364	MURTAZALI SAIYAD	1/3/2016
160	193172	SOMABHAI CHAVDA	7/3/2016



Dr H M Desai Oral Cancer Treatment Center
Department of Oral and Maxillofacial Surgery
Faculty of Dental Science
Dharmsinh Desai University, Nadiad-380071



161	194848	NANDKISHOR TRIVEDI	10/3/2016
162	195927	NAZMA NAVSADHAVALA	15/4/2016
163	196080	KOKILABEN THAKOR	21/3/2016
164	201734	VIMAL CHAUHAN	02/05/2016
165	201818	ARUN MISTRY	07/05/2016
166	201413	RASHIDA VOHRA	28/05/2016
167	SRC 29700	GIRISHBHAI RANA	30/05/2016
168	202061	SABIBEN THAKOR	30/05/2016
169	202290	ALPESH PATEL	01/06/2016
170	202755	ISHWAR PATEL	07/06/2016
171	SRC 29848	UPENDRA S. DAVE	11/06/2016
172	SRC 29089	AMRIBEN BHARWAD	13/06/2016
173	203319	AASHIQE S MALEK	14/06/2016
174	203693	BHARAT PARMAR	18/06/2016
175	SRC 29907	MAGANBHAI THAKOR	15/06/2016
176	204113	SACHIN RAWAL	23/06/2016
177	204790	MANGILAL MARWADI	01/07/2016
178	204886	JAYESH HARIJAN	02/07/2016
179	204919	HARSHADBHAI PATEL	04/07/2016
180	204880	LALJIBHAI PARMAR	04/07/2016



Dr H M Desai Oral Cancer Treatment Center
Department of Oral and Maxillofacial Surgery
Faculty of Dental Science
Dharmsinh Desai University, Nadiad-380071



181	205313	HARESH RANPARIYA	08/07/2016
182	SRC 30208	ZULEKH MALEK	11/07/2016
183	205684	ROJINABEN VOHRA	13/07/2016
184	202348	BHAGUBHAI SUTHAR	14/07/2016
185	205862	VITTHALBHAI ZALA	15/07/2016
186	SRC 30274	ARVIND BAROT	15/07/2016
187	205825	PINAL PANCHAL	15/07/2016
188	205818	MADHUBEN DESAI	15/07/2016
189	205680	MAHESH SOLANKI	15/07/2016
190	206222	SALMANKHAN B PATHAN	20/07/2016
191	206297	BHAVESH C MAHIDA	20/07/2016
192	177259	VASIM SHEKH	27/07/2016
193	207302	CHANDUBHAI SOLANKI	01/08/2016
194	198878	RAMESH S VASAVA	03/08/2016
195	207813	SULTANA MALEK	06/08/2016
196	207929	KANUBHAI PARMAR	08/08/2016



Dr H M Desai Oral Cancer Treatment Center
Department of Oral and Maxillofacial Surgery
Faculty of Dental Science
Dharmsinh Desai University, Nadiad-380071



Treatments Done



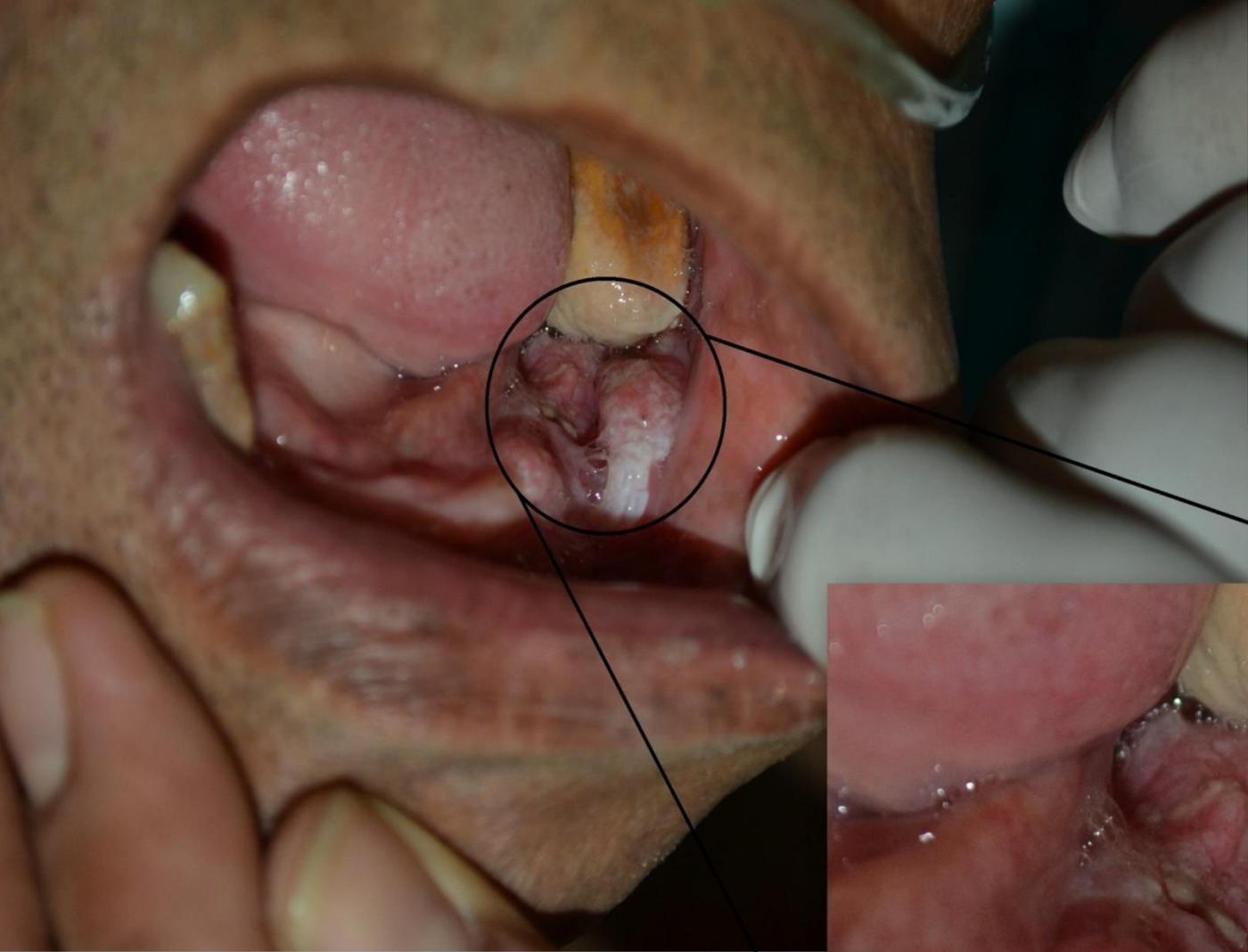

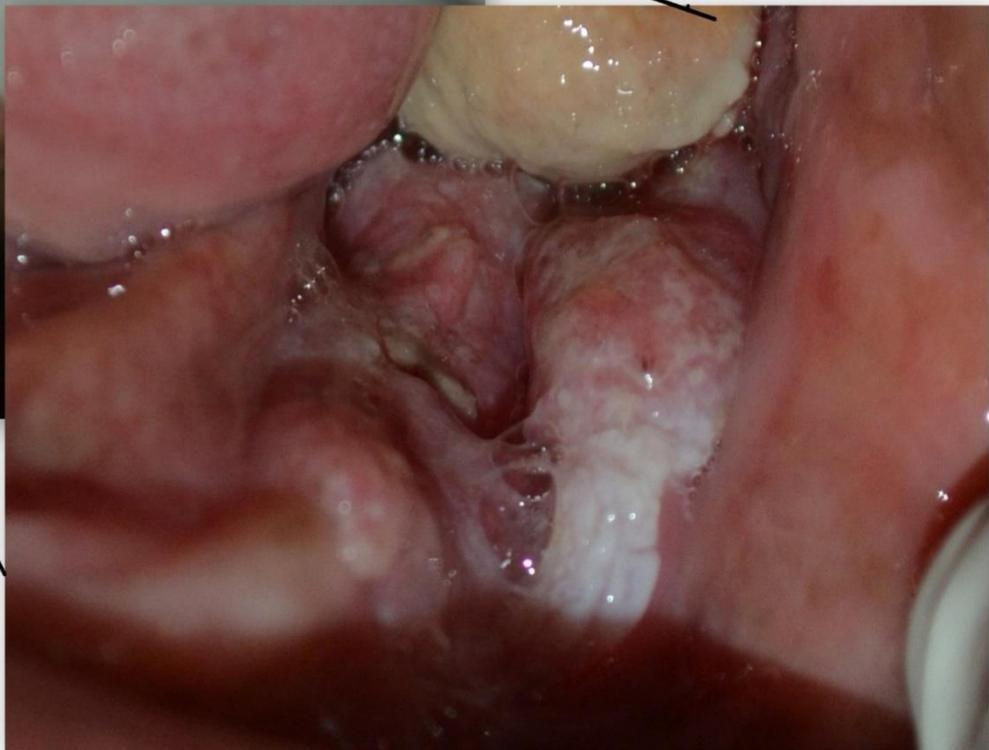

Mr. Chandrakantbhai Patel Age : 52 years
Carcinoma of RMT and MAndible
Neck Dissection + Hemimandibulectomy + PMMC Reconstruction



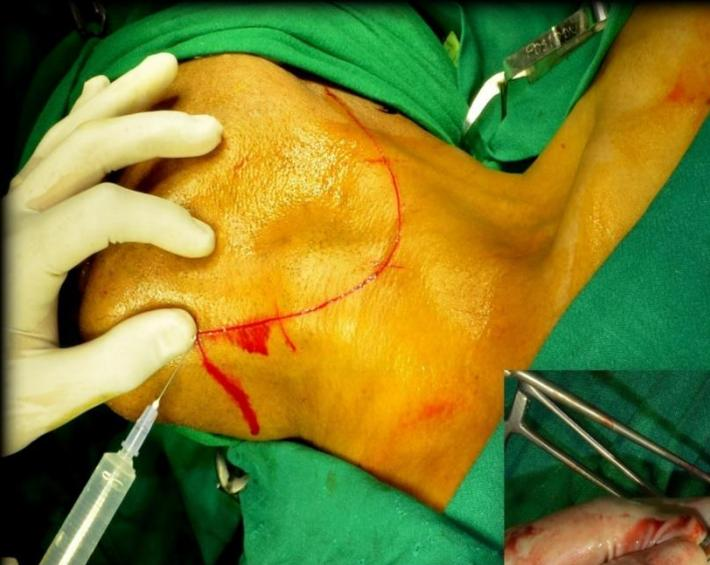

Incision Taken for MND 2



Flap Elevation



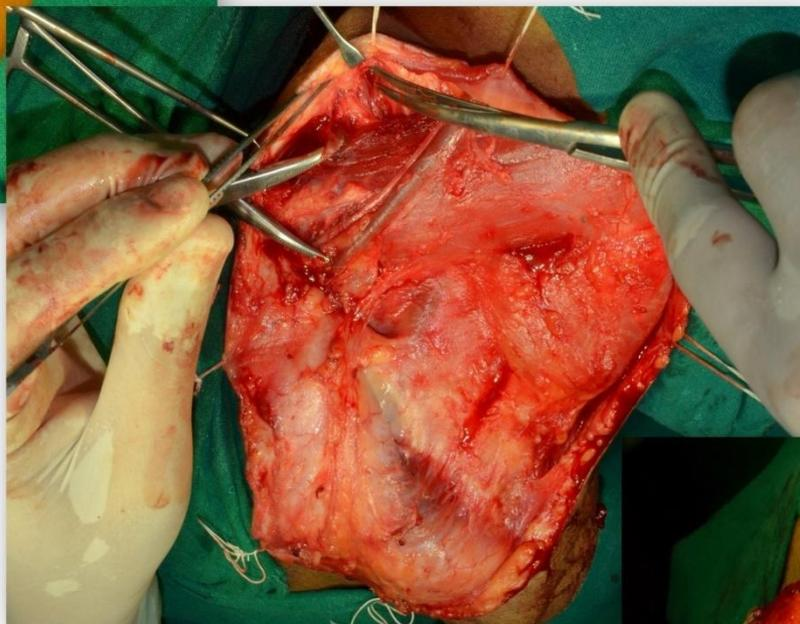

MND 2 Done



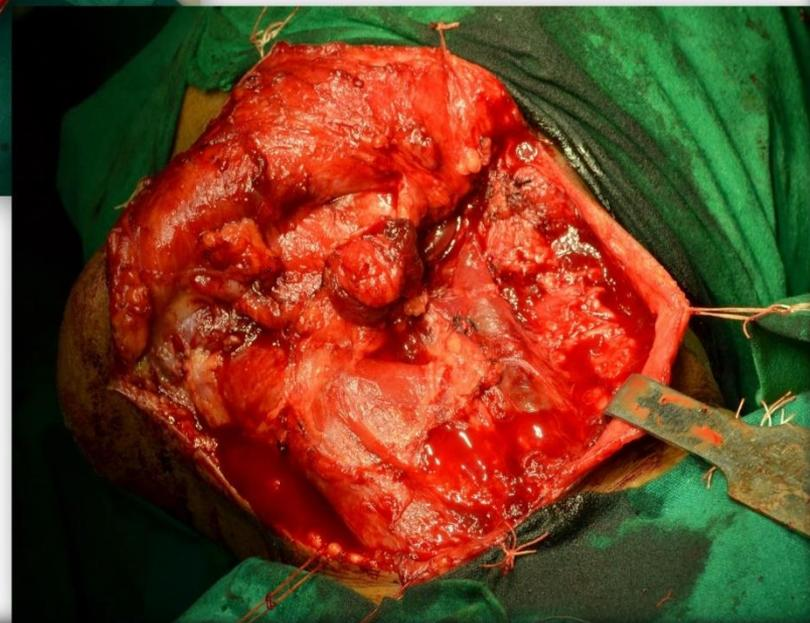

Carcinoma of Retromalar Trigone and Mandible
MND2 + Hemimandibulectomy + PMMC Flap Reconstruction



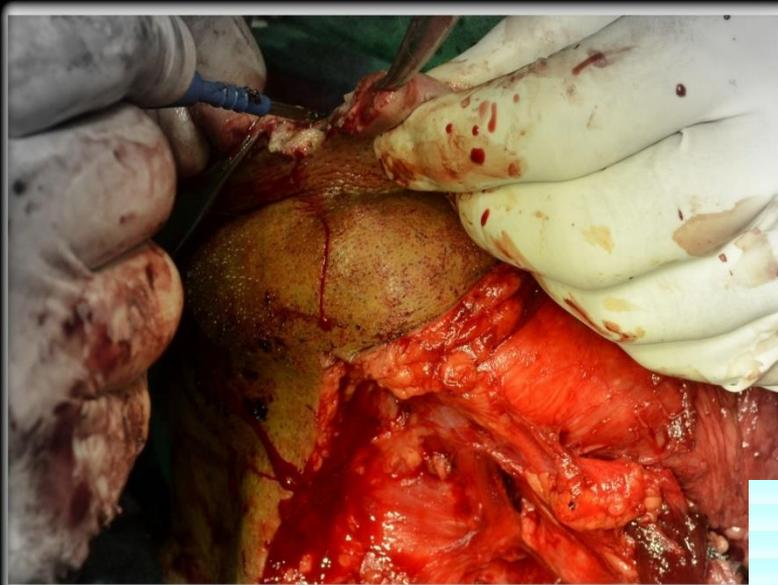

Incision Taken



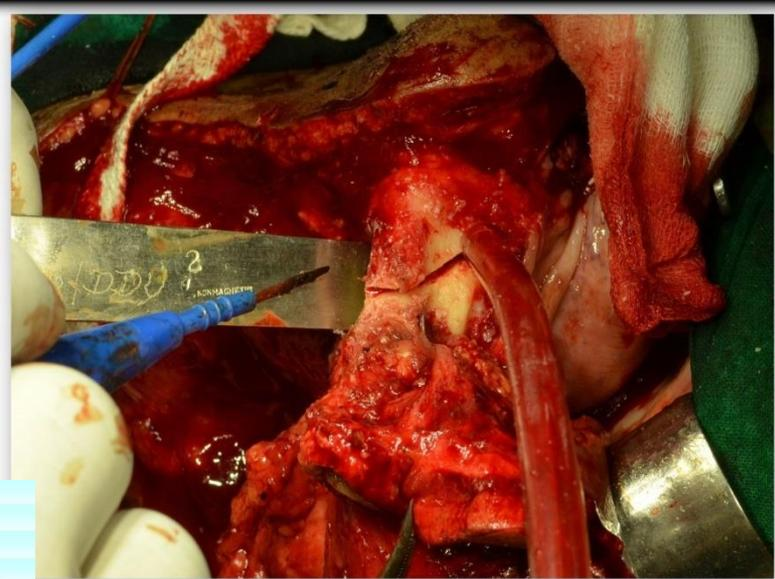

Hemimandibulectomy



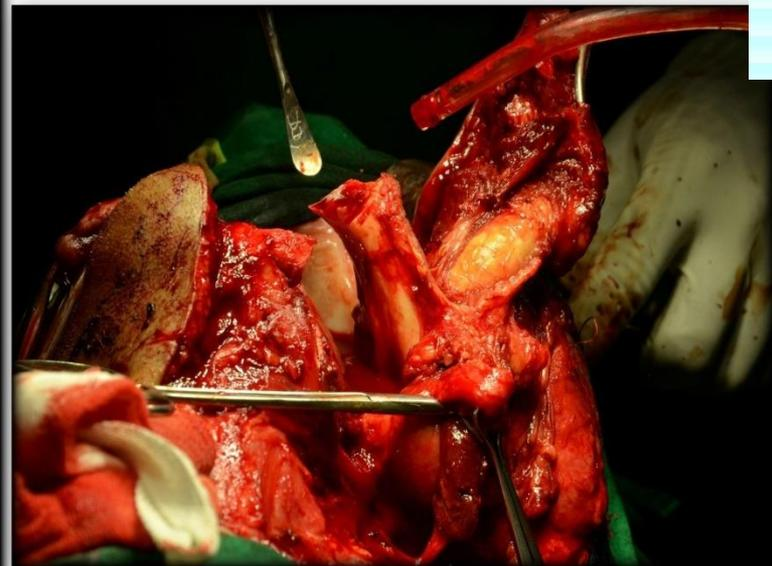

Mandible Raised



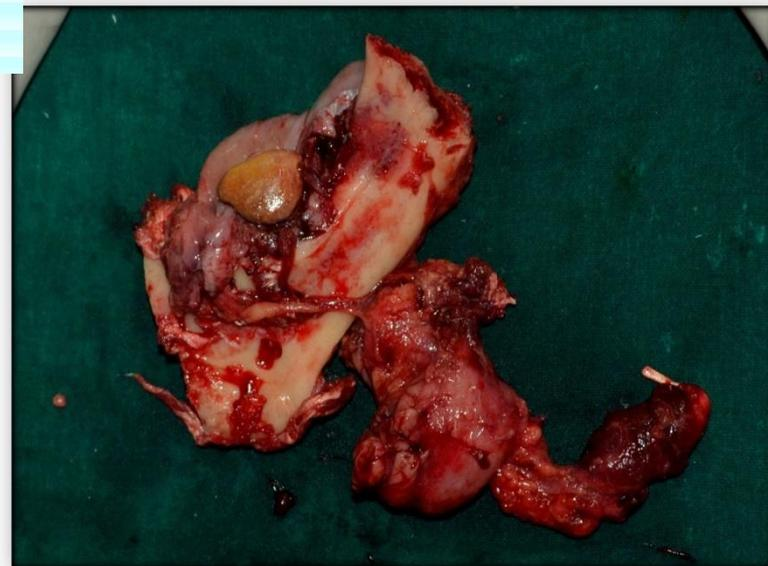

Specimen Removed



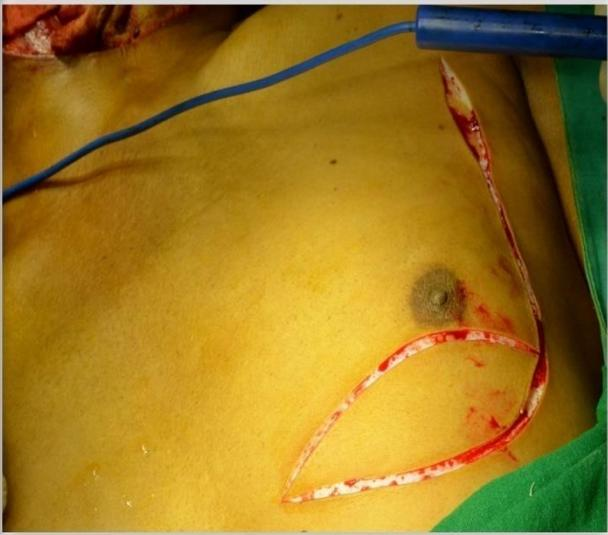

Inision For Pectoralis Major Myo-Cutaneous Flap Taken



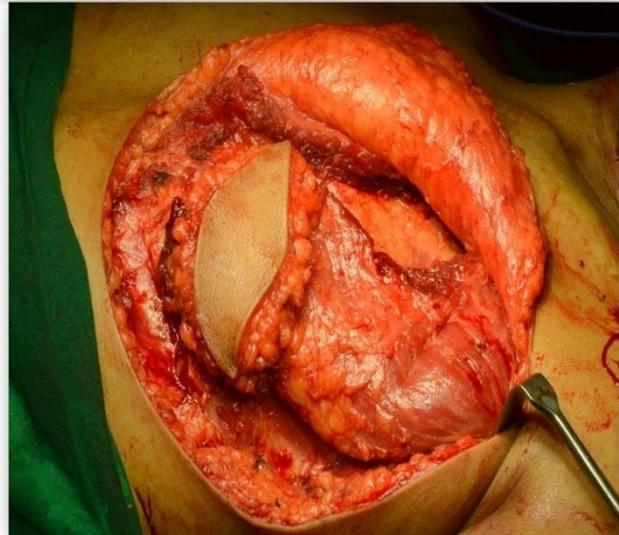

Flap Raised



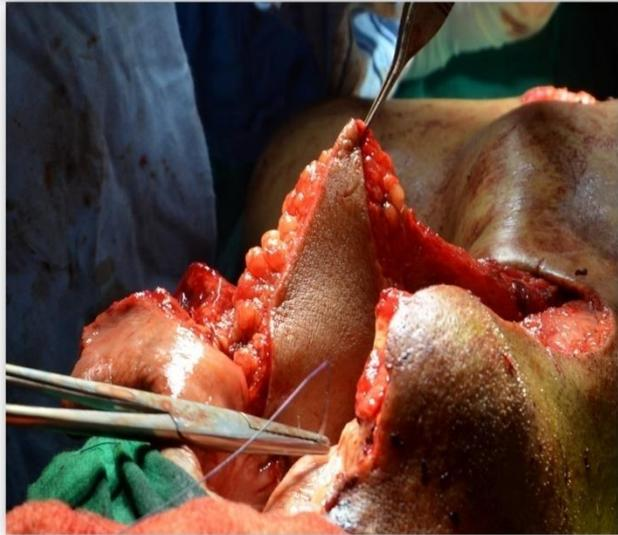

Reconstruction of the Defect using PMMC



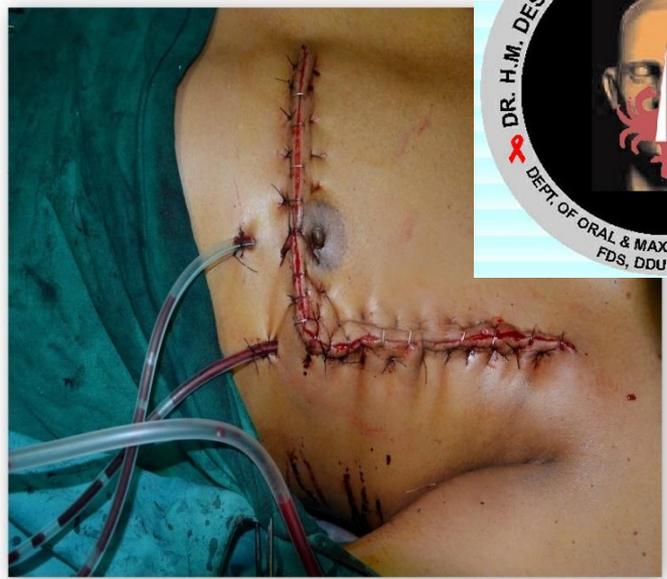

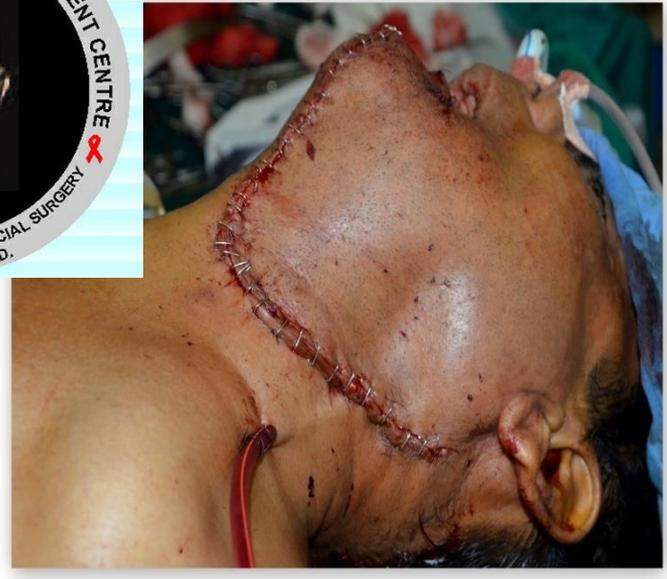

Closure Along with Drain Established



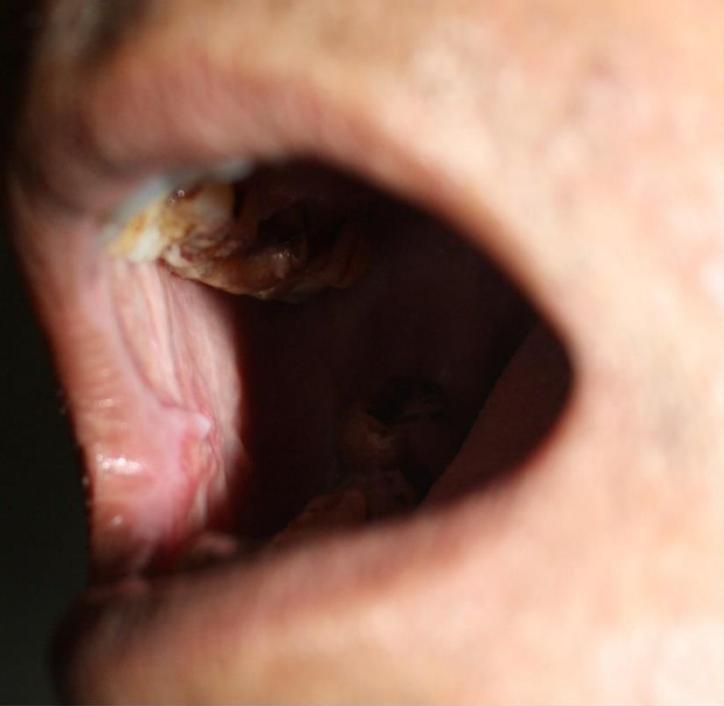

Age : 46 years
Carcinoma of Buccal
Mucosa and
Orbicularis Oris

MND 2 + Wide Local Excision +
Naso Labial Flap Reconstruction



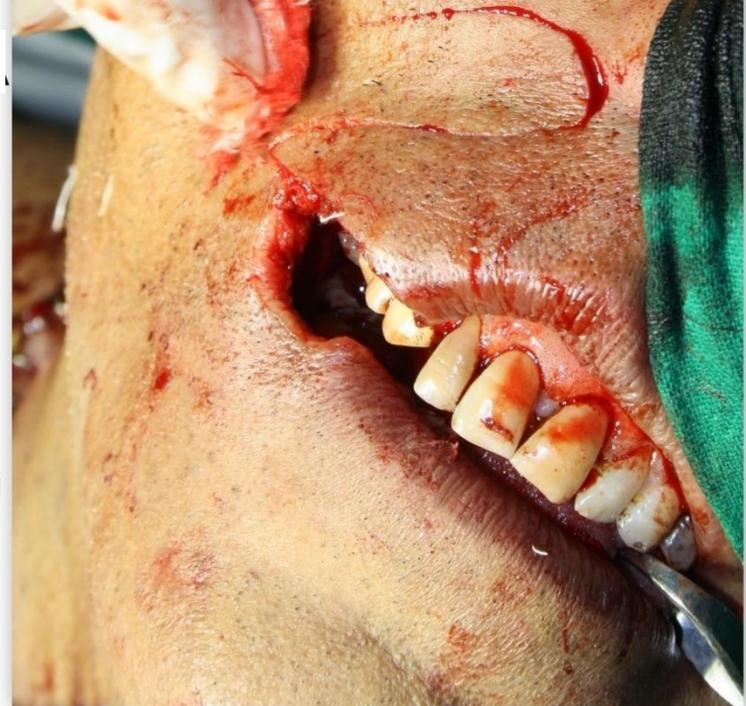

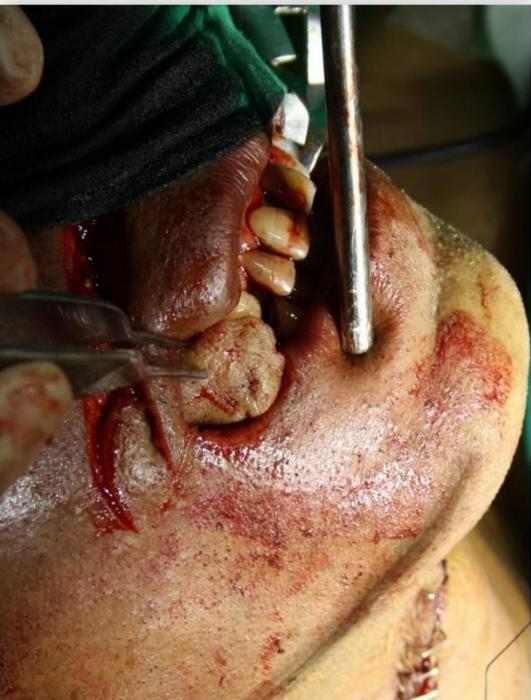

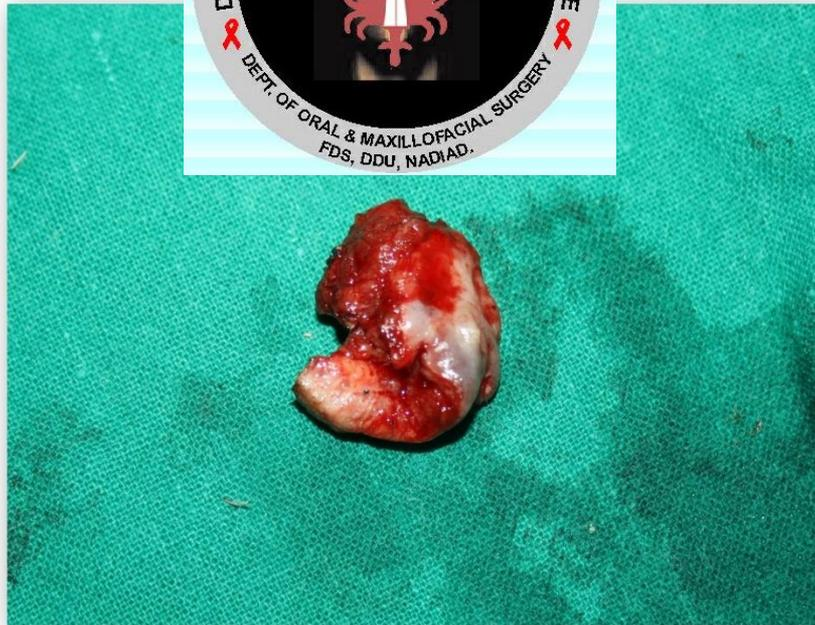

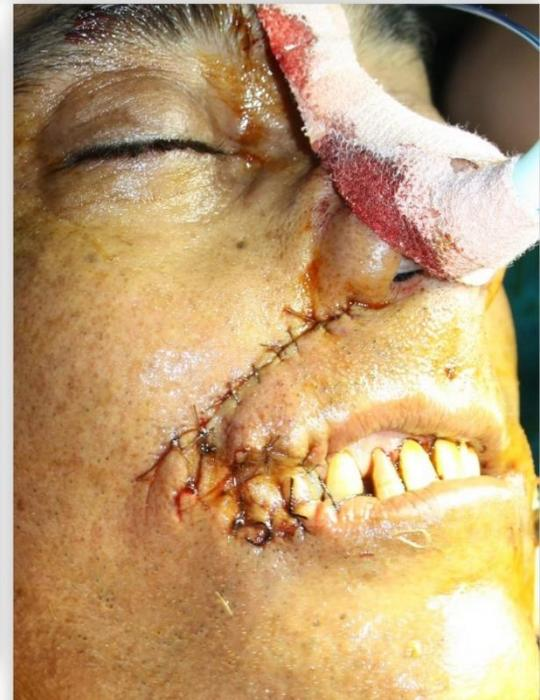

Carcinoma of Buccal
Mucosa and
Orbicularis Oris
(Lymphnode Involvement)





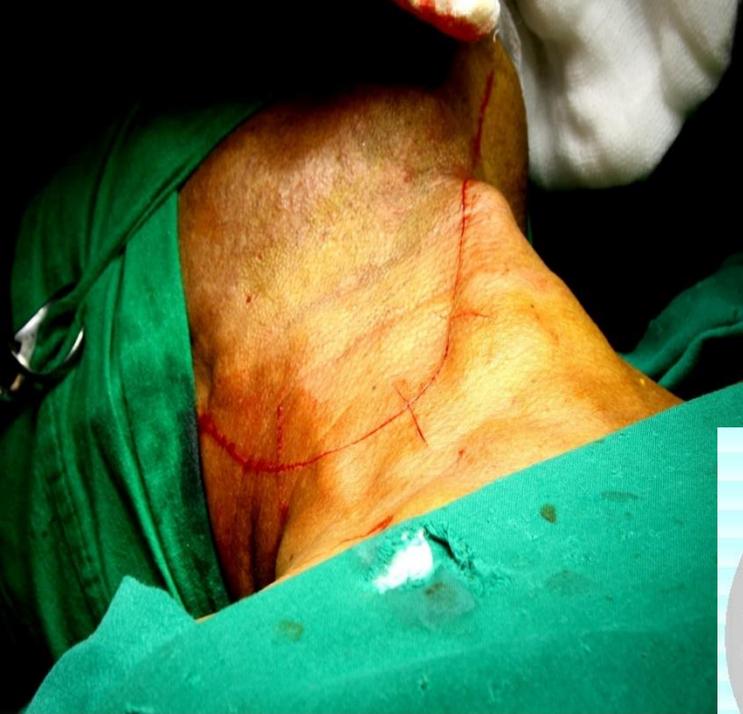

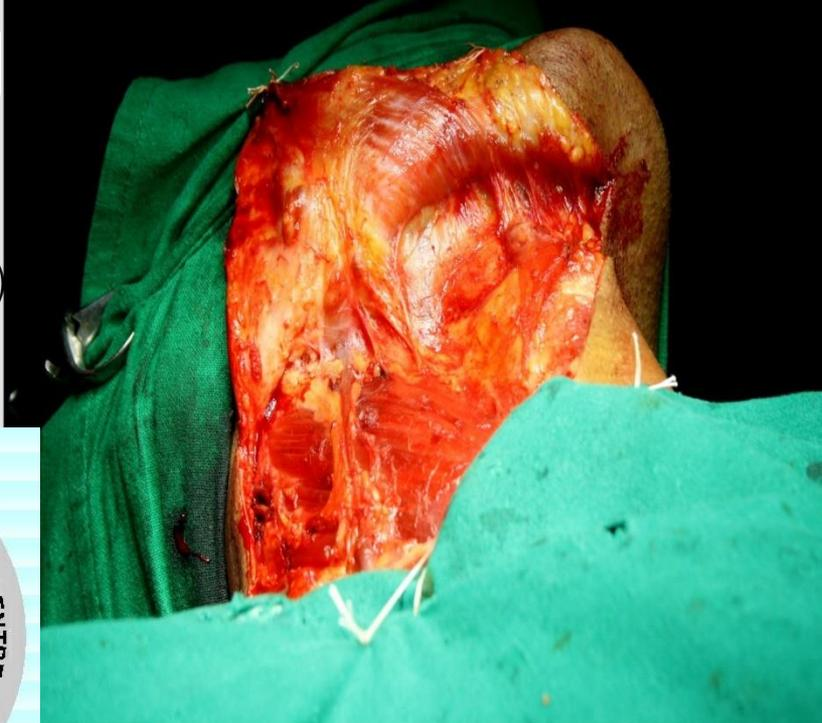

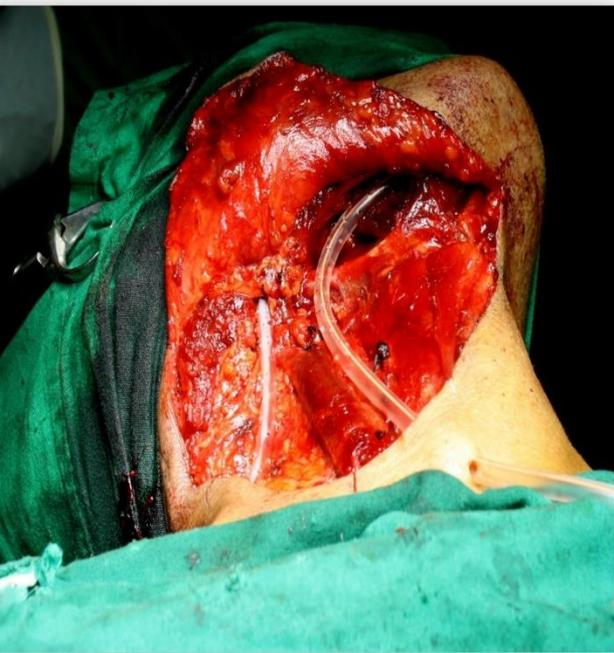

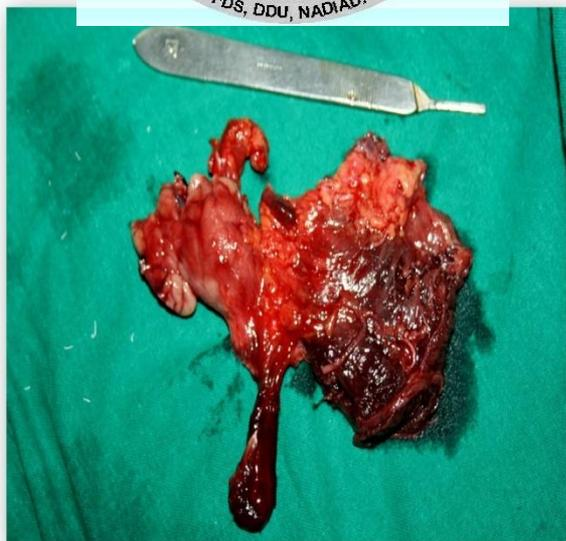

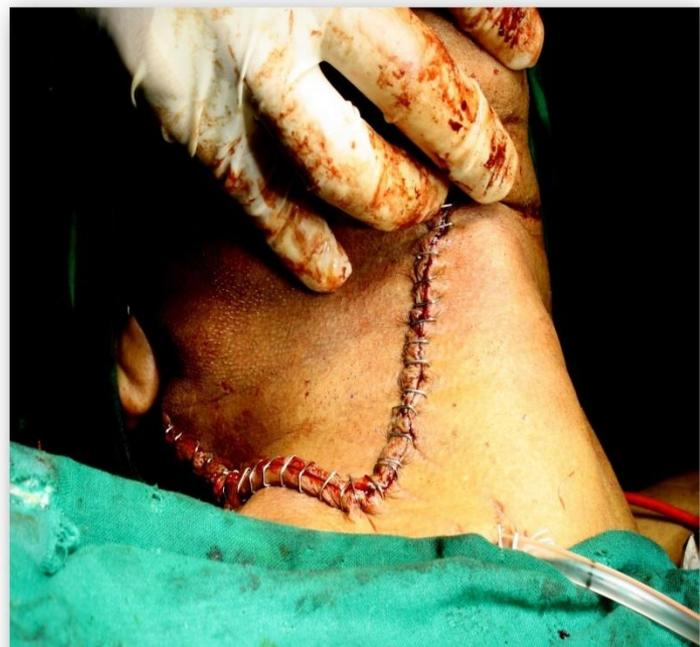

Dr H M Desai Oral Cancer Treatment Center
Department of Oral and Maxillofacial Surgery
Faculty of Dental Science
Dharm Singh Desai University, Nadiad-380071



Mr. Gordhanbhai Baraiya

Carcinoma in Retromolar Trigone (Right Side)





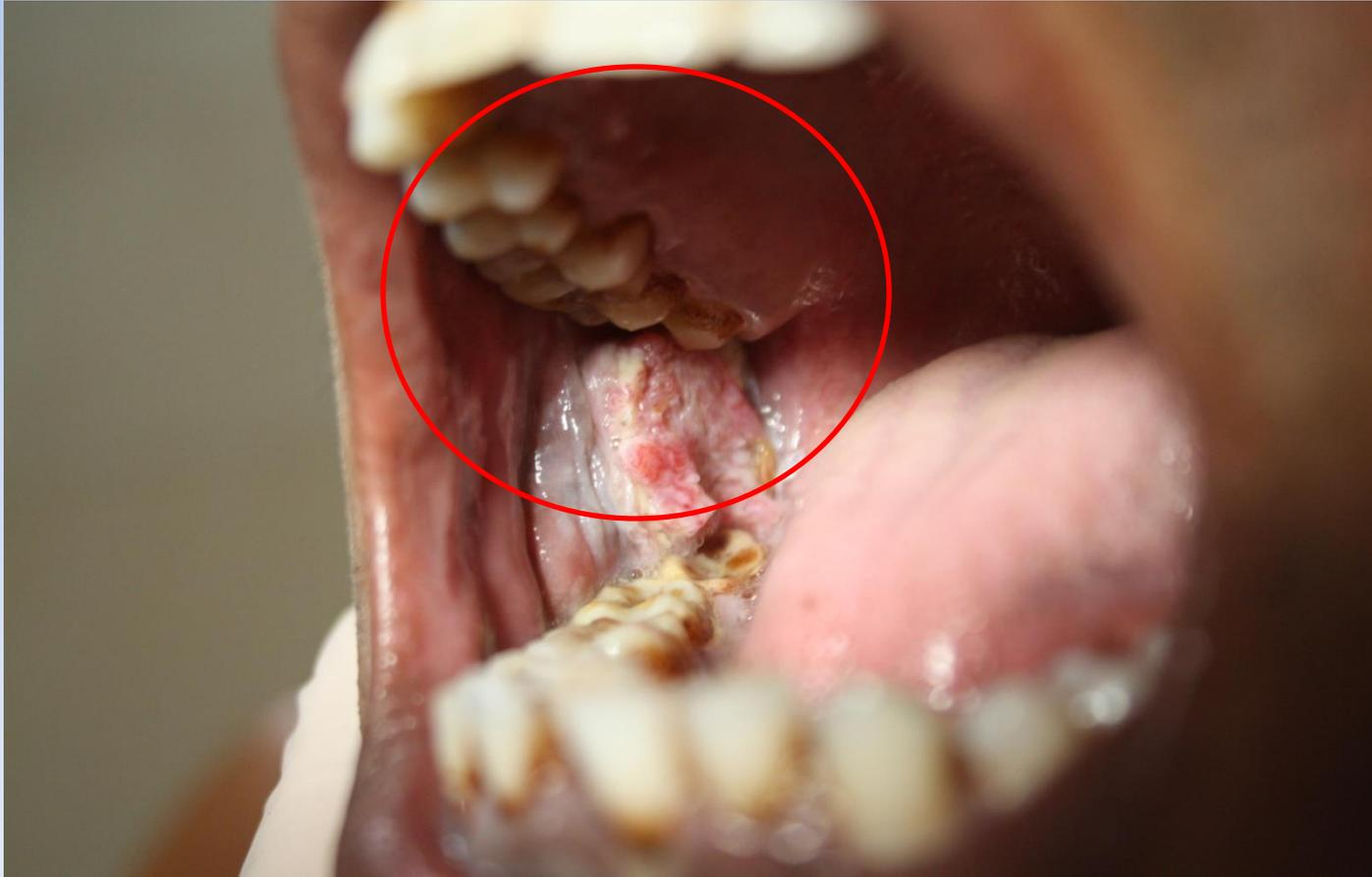

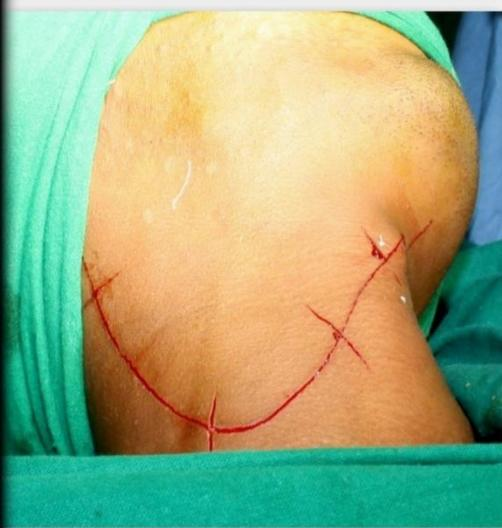

U-Shaped Incision



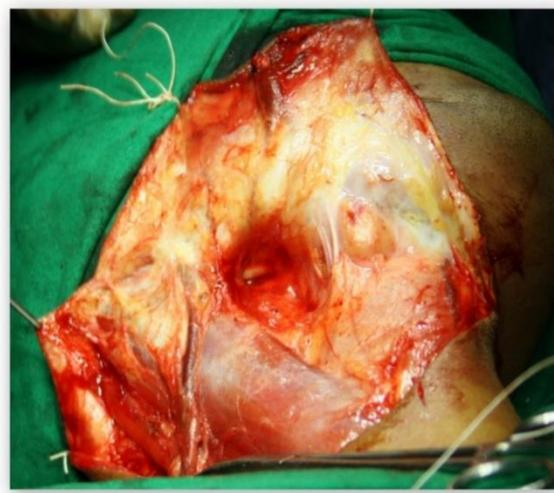

Flap Elevation



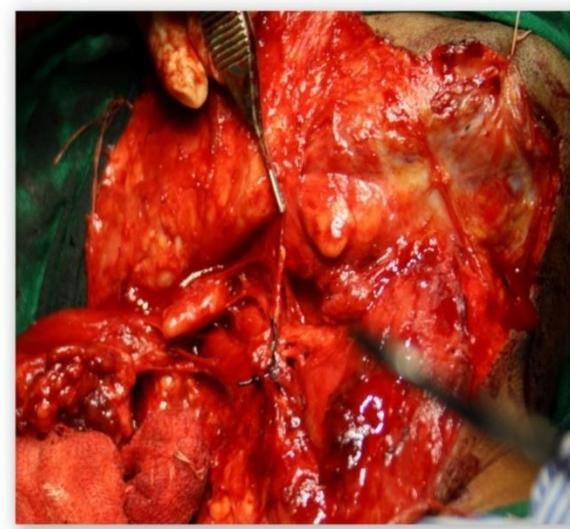

Enlarged Lymph Nodes



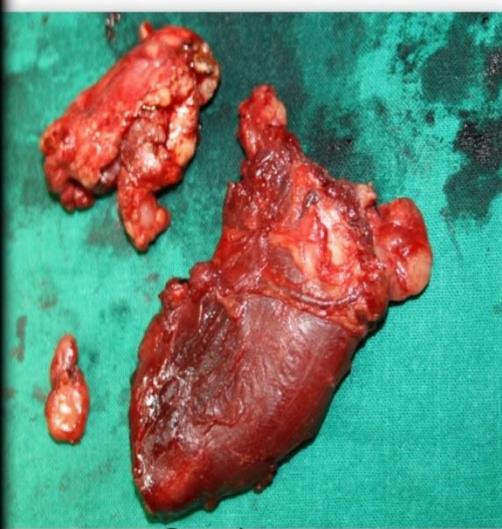

Specimen



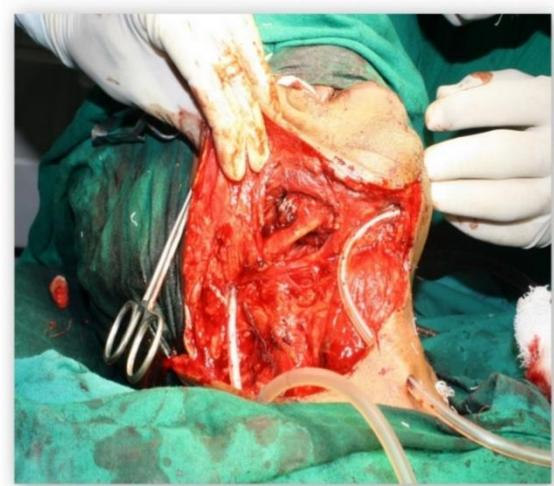

Drains Set



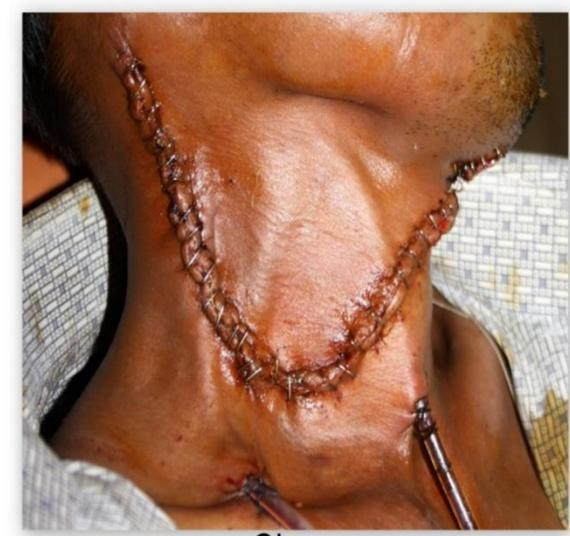

Closure

Gordhan Baraiya Age: 34 years
MND 2 + Wide Local Excision



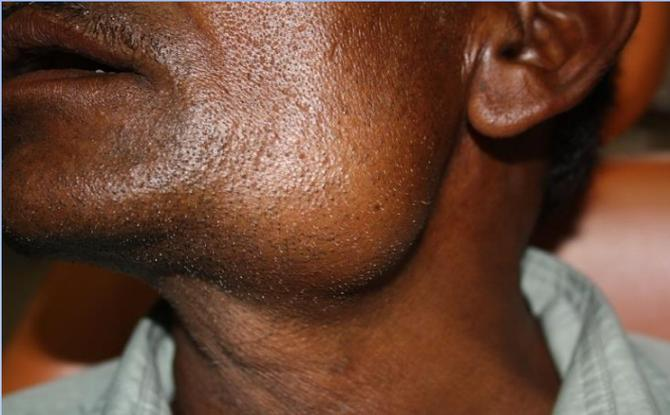

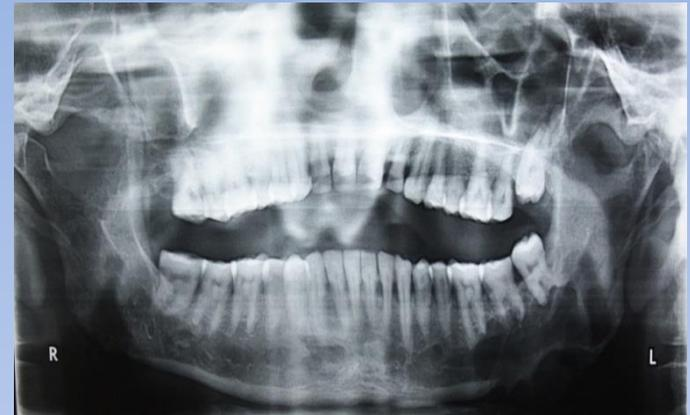

**En Bloc
Resection
along with
Reconstructio
n**



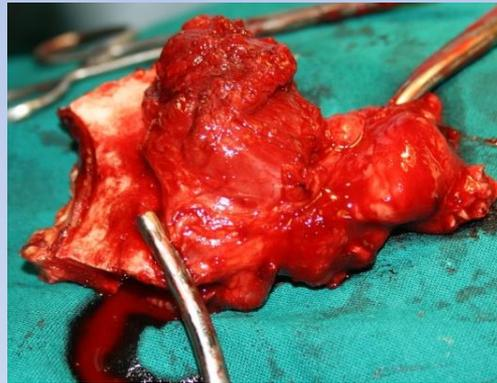

Ameloblastoma





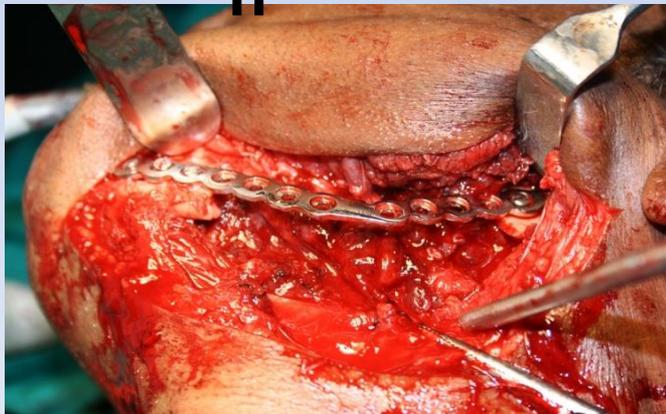

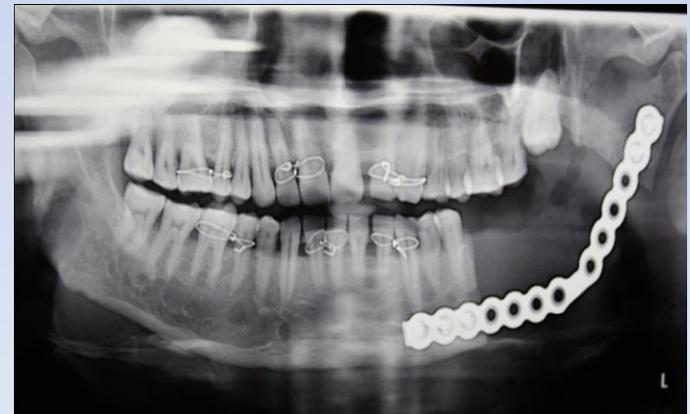

Dr H M Desai Oral Cancer Treatment Center
Department of Oral and Maxillofacial Surgery
Faculty of Dental Science
Dharmsinh Desai University, Nadiad-380071

Mrs. Daminiben Shripal





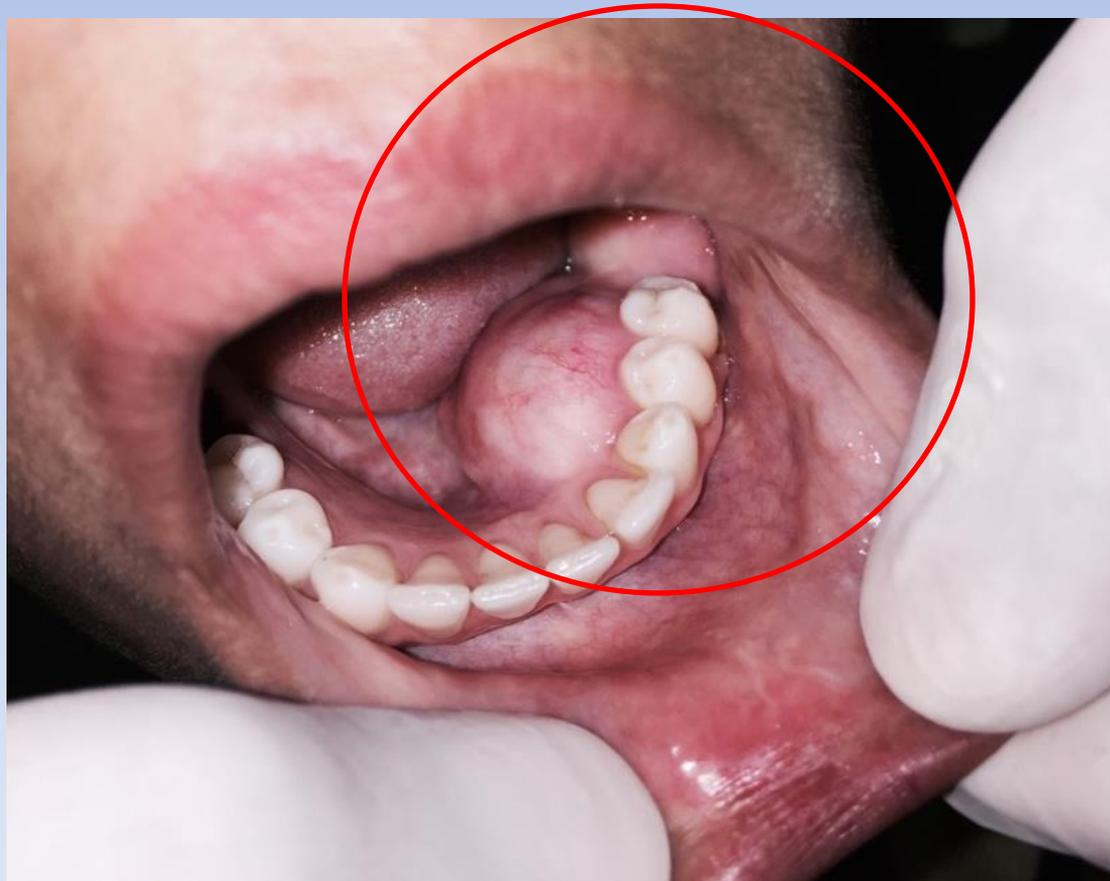

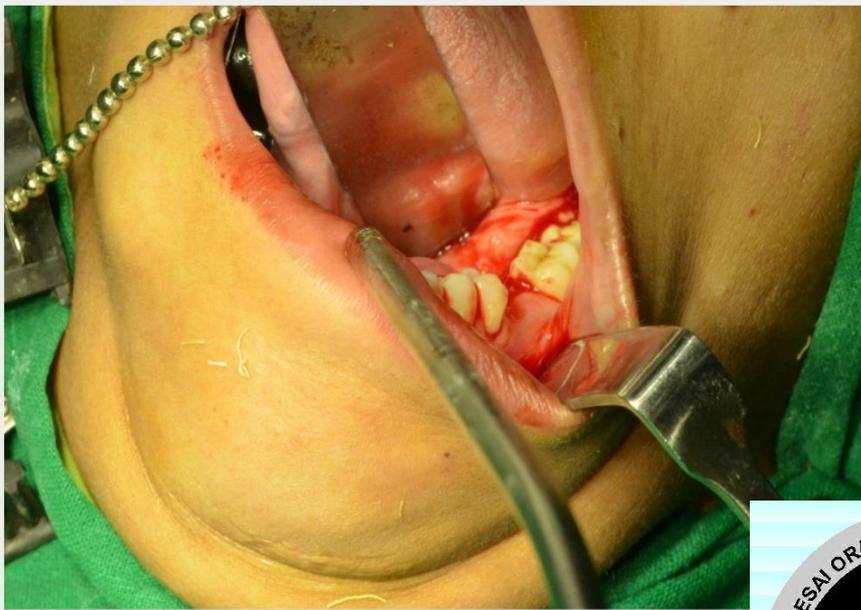

Incision Taken



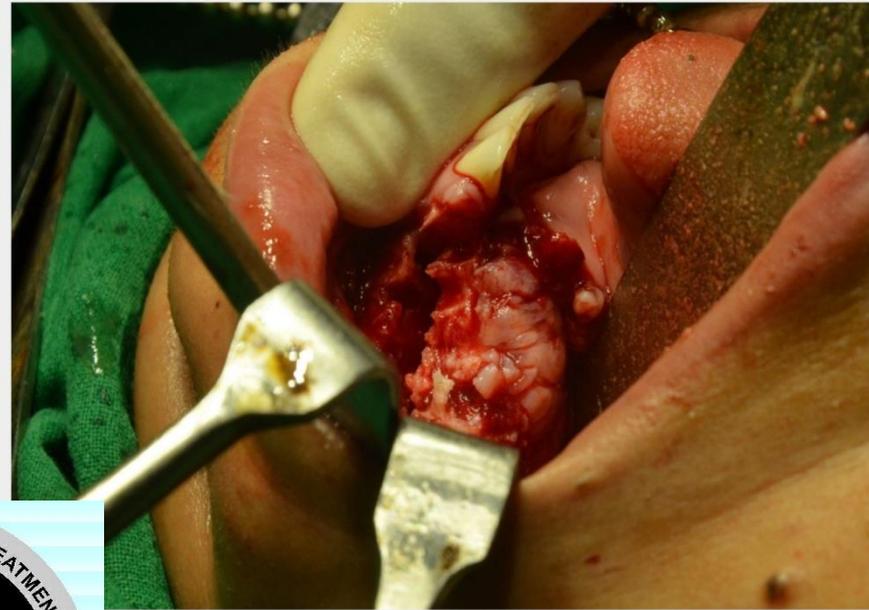

Removal of Lesion



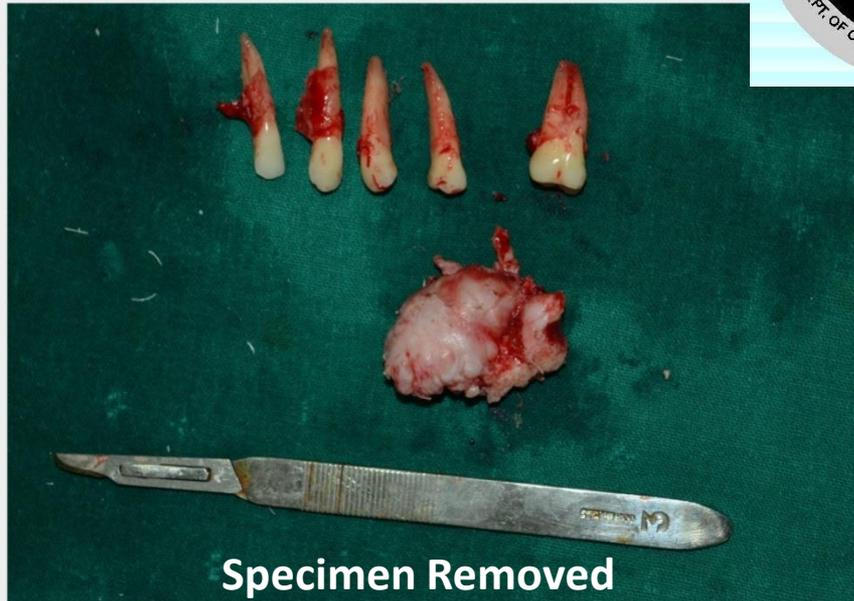

Specimen Removed



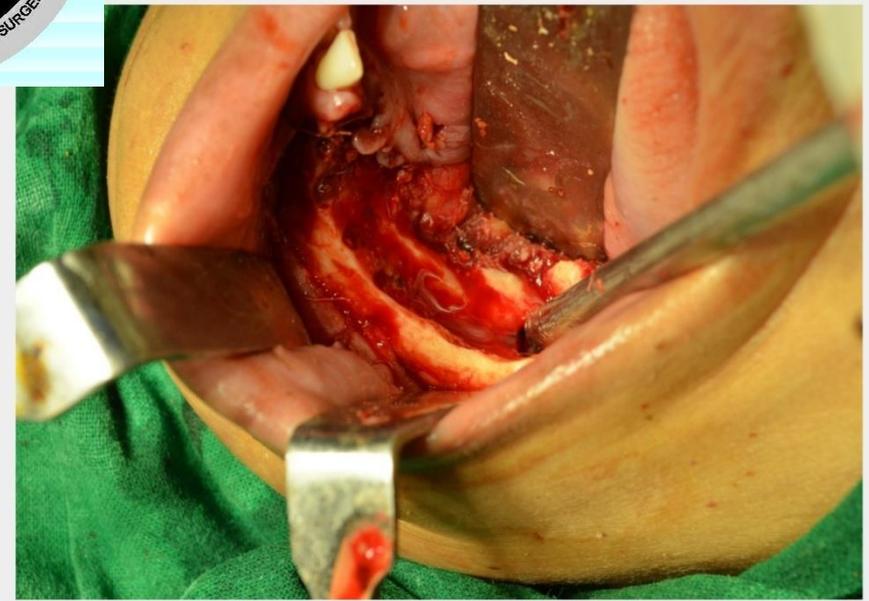

Ameloblastoma



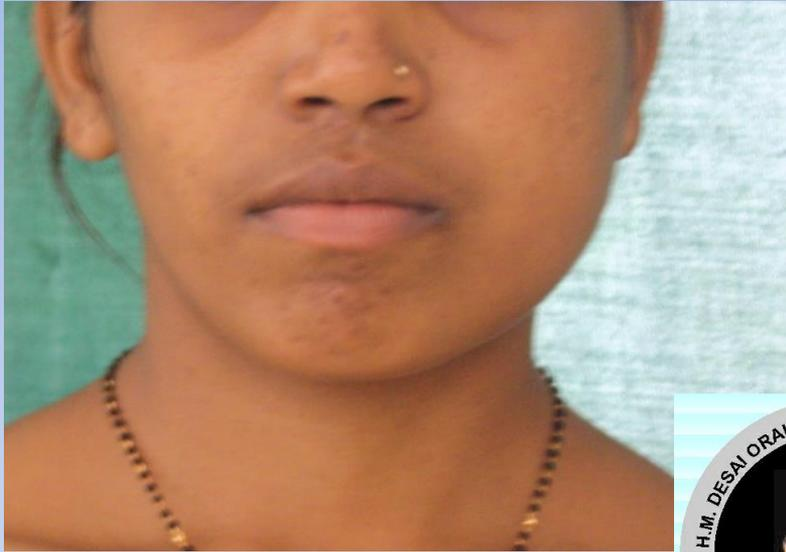

Extra Oral Swelling Asymmetry



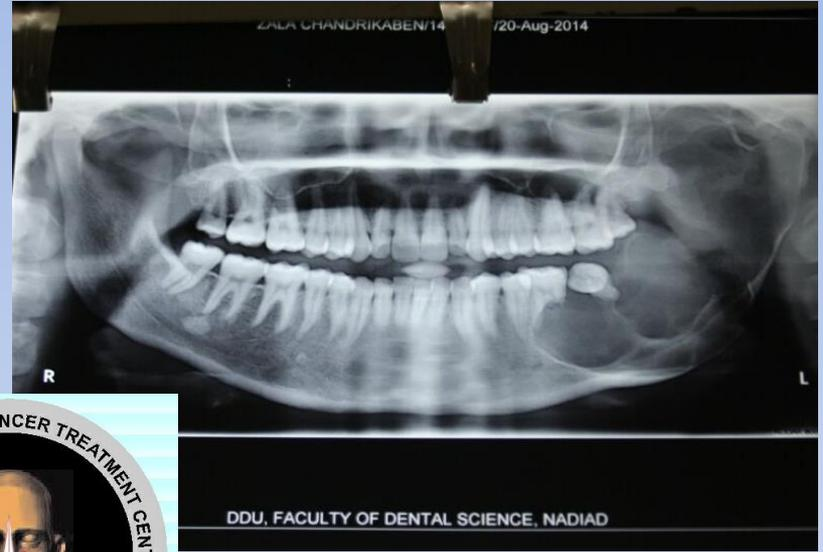

Left Side Radiolucency



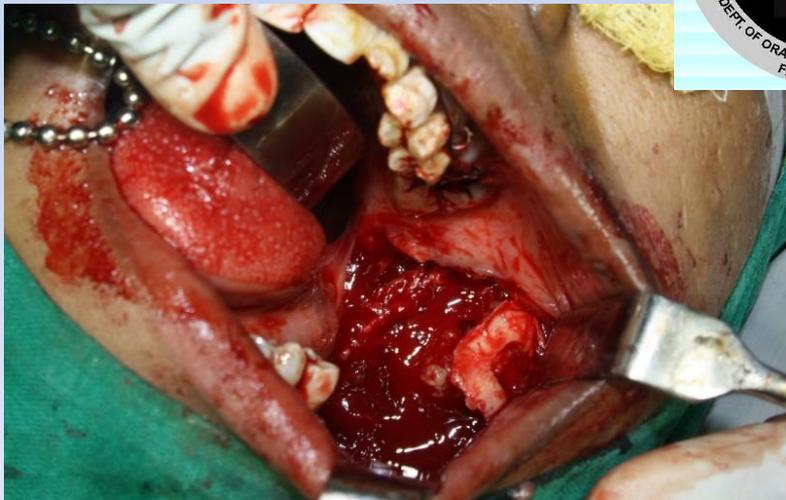

Defect After Removal of Tumor



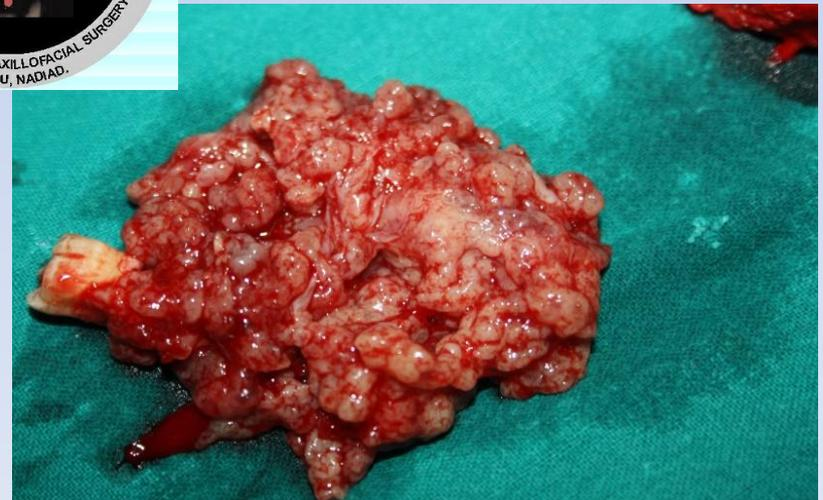

Removed Specimen

Mr. Rakesh Bhai Kachiya

Carcinoma of Right Mandible

Treatment Done: Hemimandibulectomy + MND2



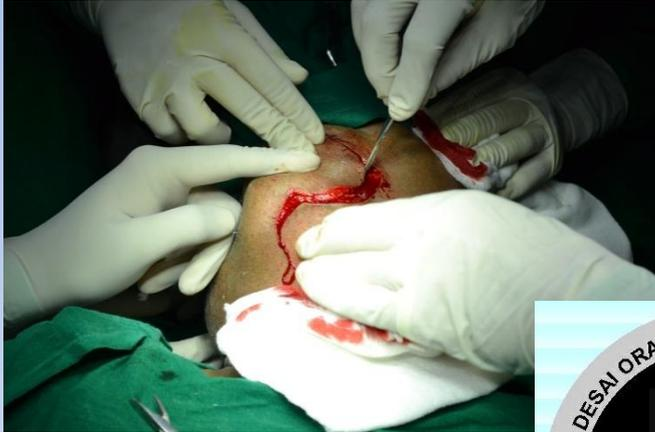

Incision Taken



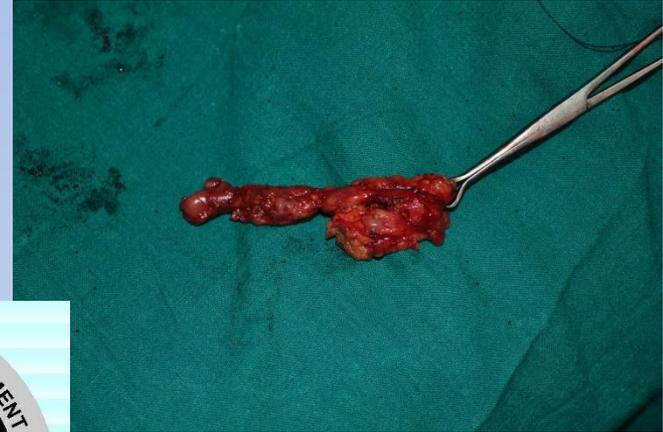

Lymph Nodes Excised



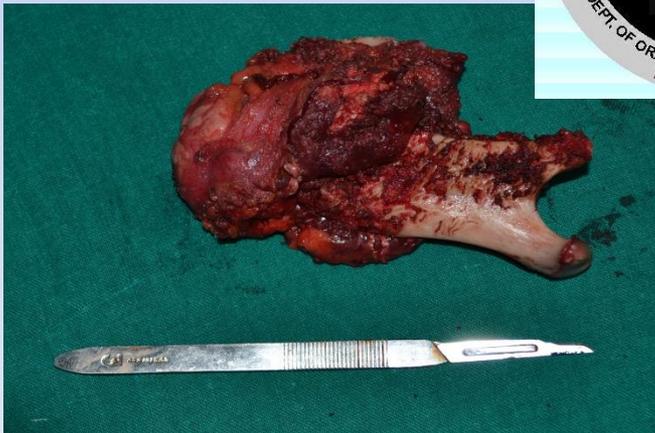

Hemimandibulectomy



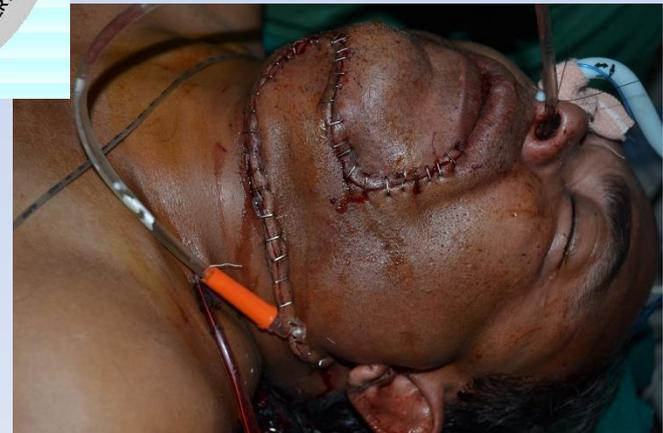

Sutures Taken

Mr. Rakesh Kacchiya
Carcinoma of Lower Alveolus



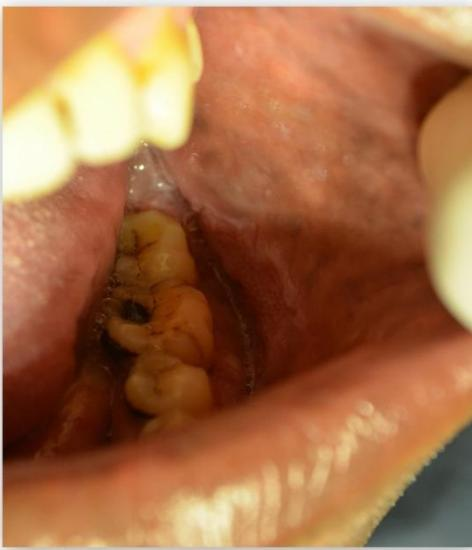

Ca Lower Alveolus



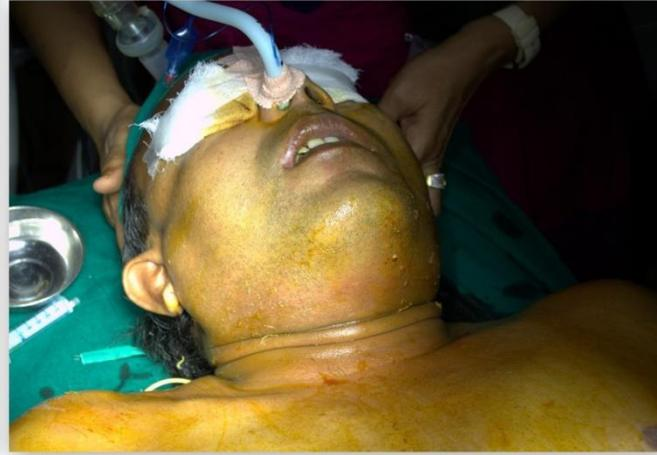

Preoperative



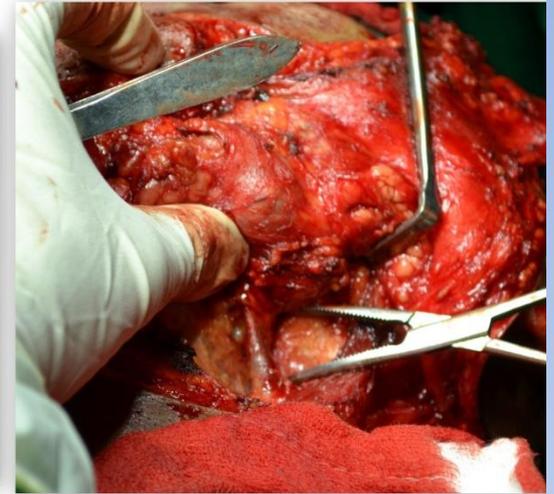

Per-Operative



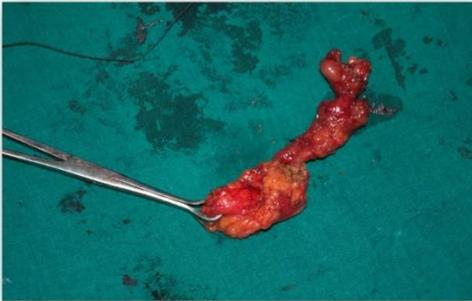

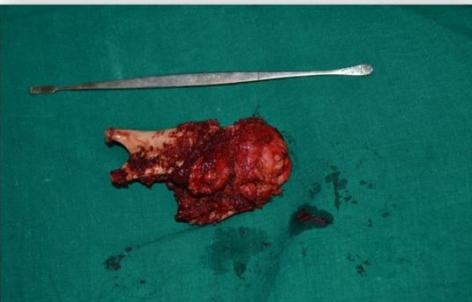

Primary and
Secondary Specimen



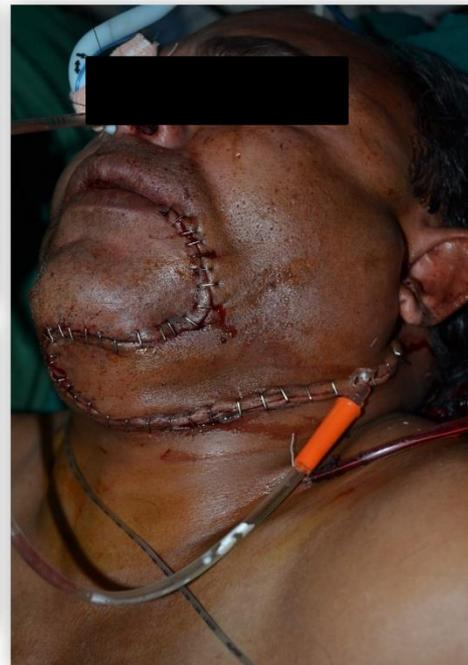

Post Operative



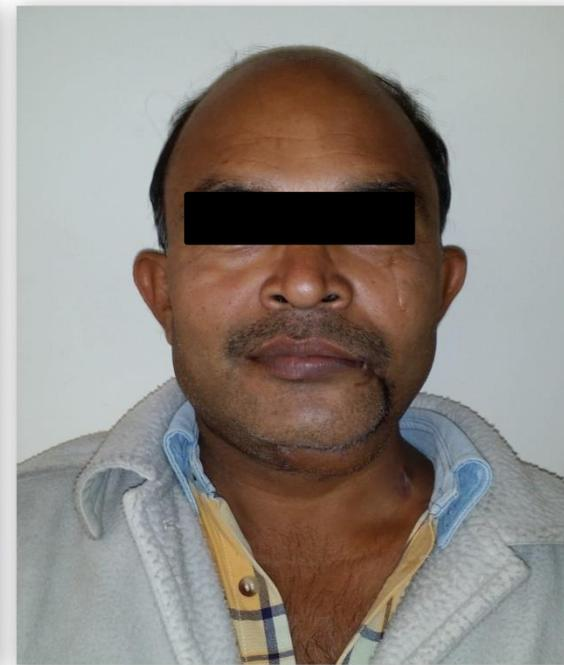

Postoperative after 1 month





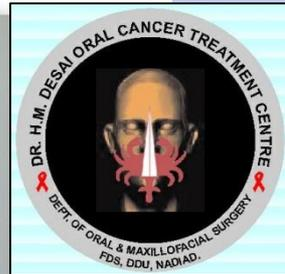

Dr H M Desai Oral Cancer Treatment Center
Department of Oral and Maxillofacial Surgery
Faculty of Dental Science
Dharm Singh Desai University, Nadiad-380071







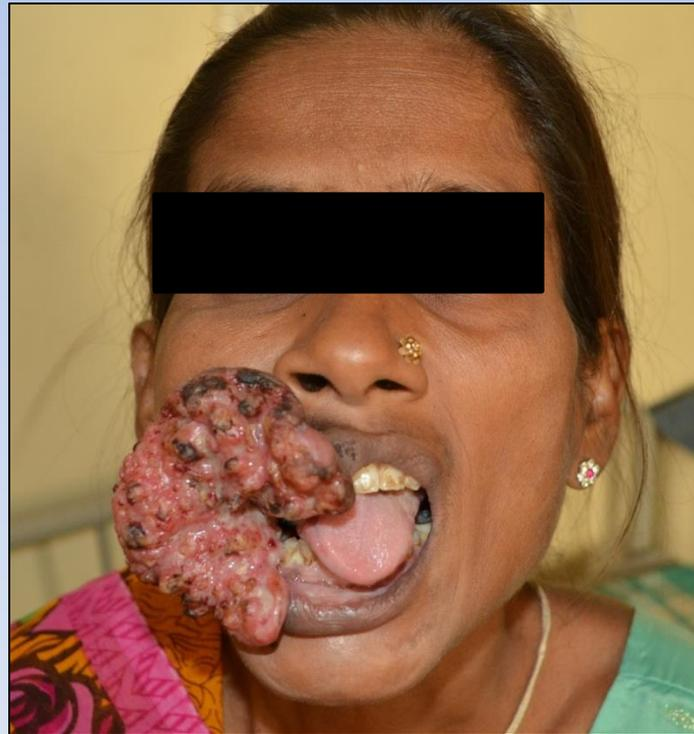

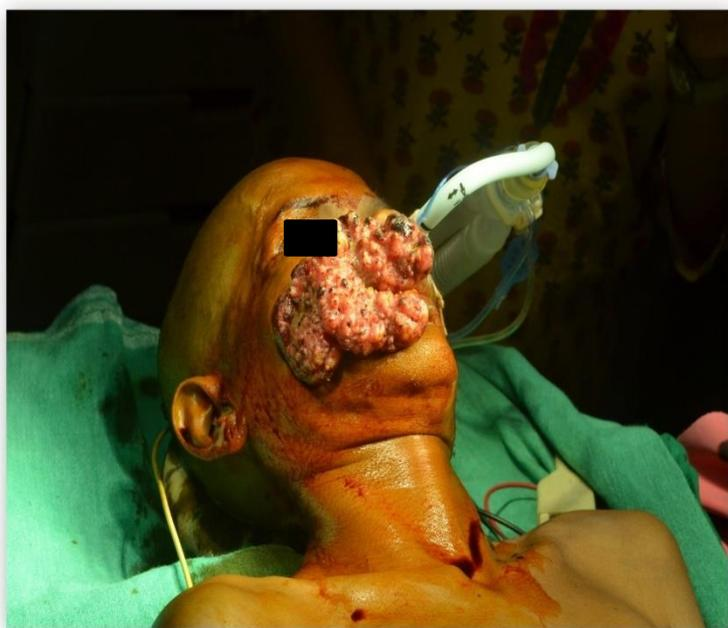

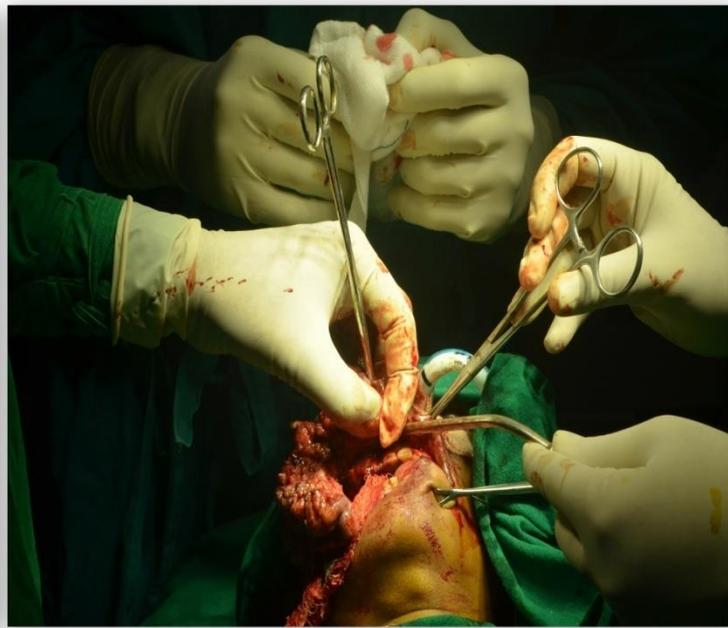

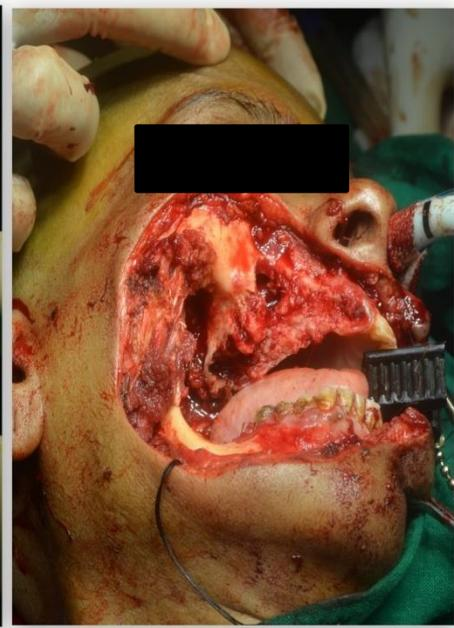

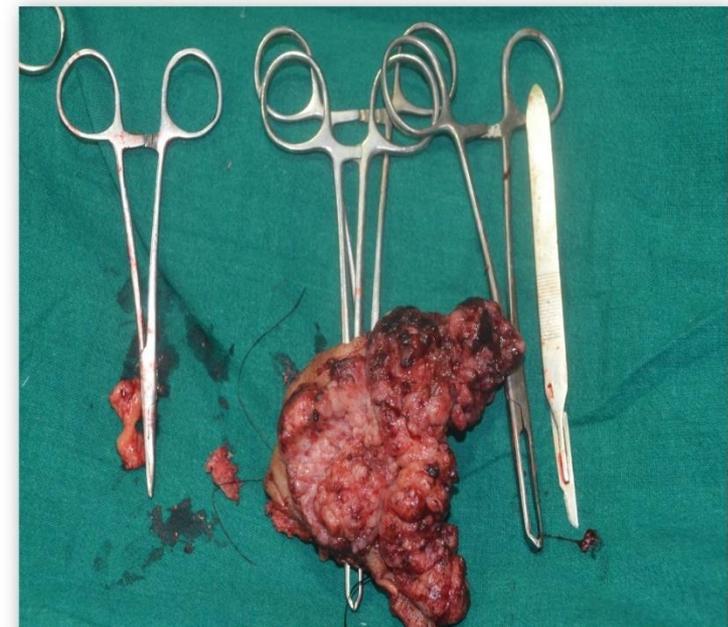

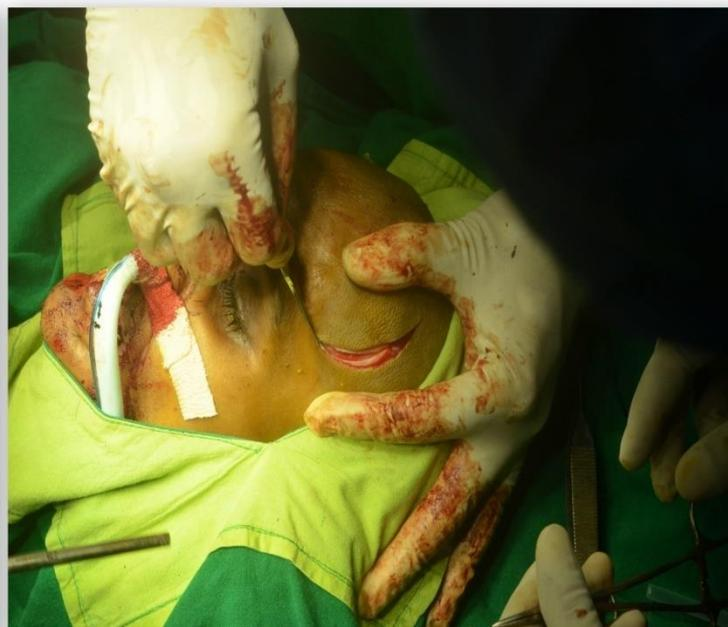

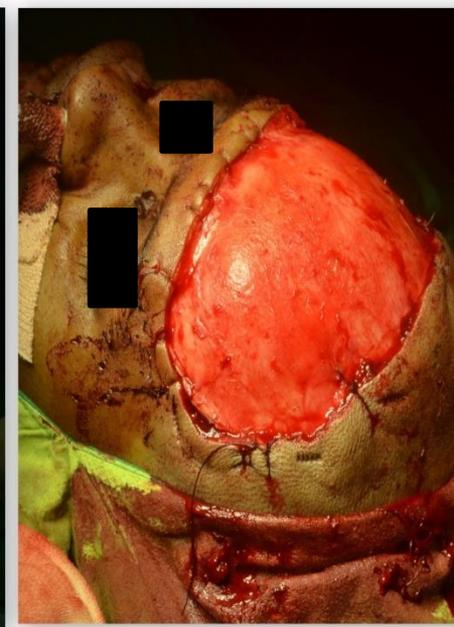

Dr H M Desai Oral Cancer Treatment Center
Department of Oral and Maxillofacial Surgery
Faculty of Dental Science
Dharm Singh Desai University, Nadiad-380071



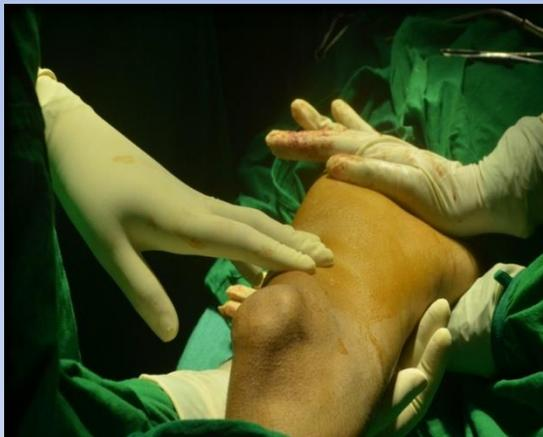

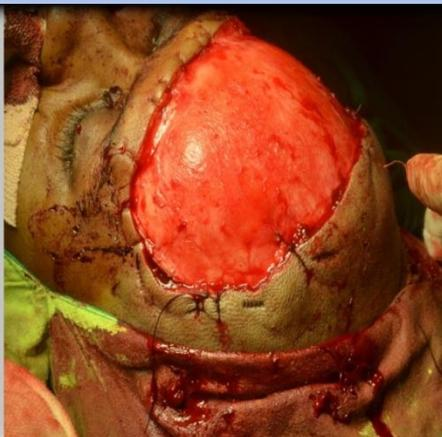

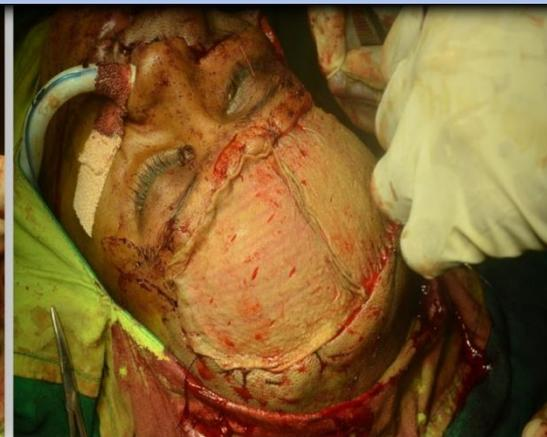

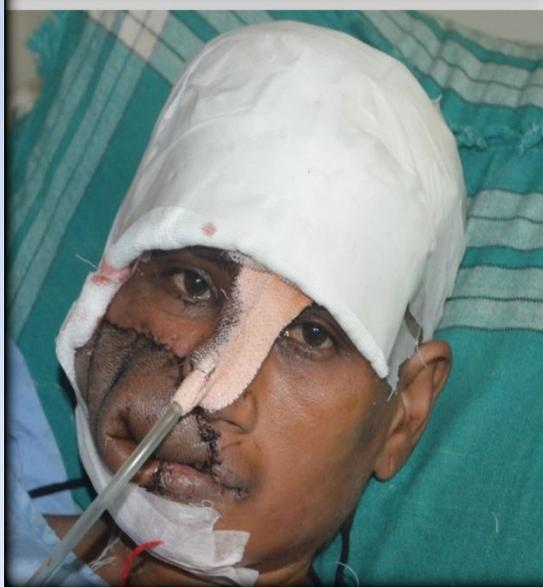

FOREHEAD FLAP was taken and the defect was corrected.

SKIN GRAFT from Thigh was taken.

POST OPERATIVE PHOTO OF THE PATIENT AFTER DRESSING.



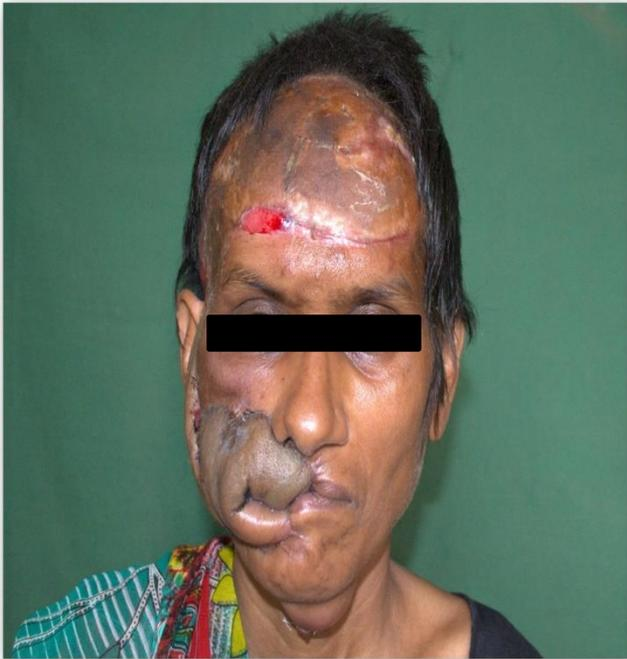

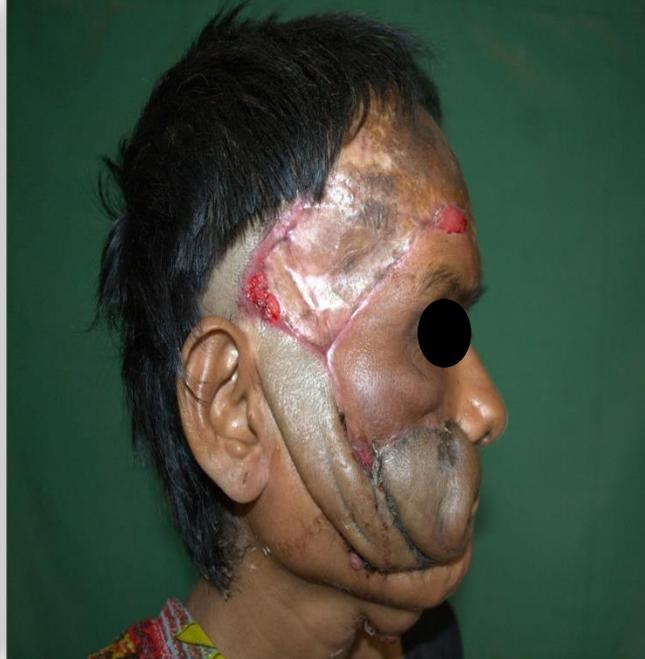

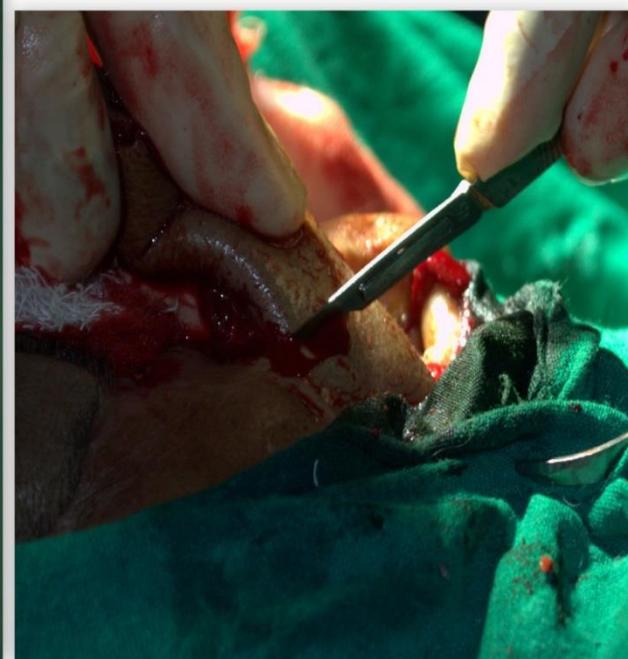

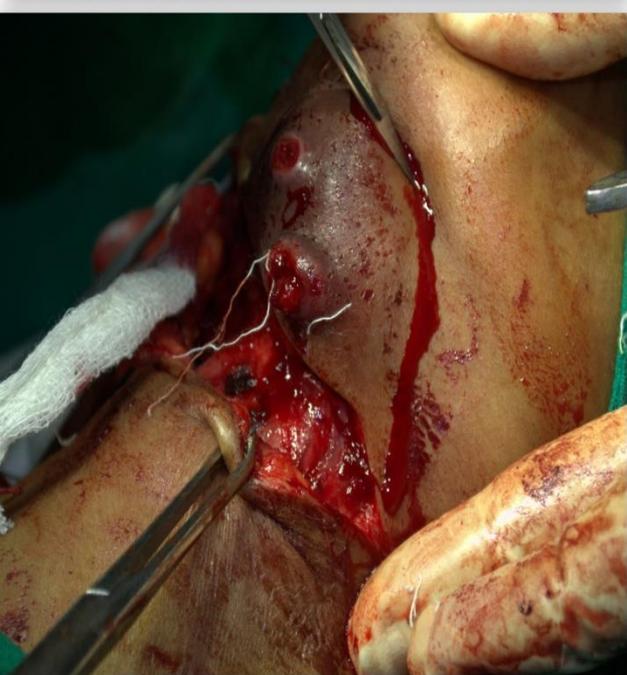

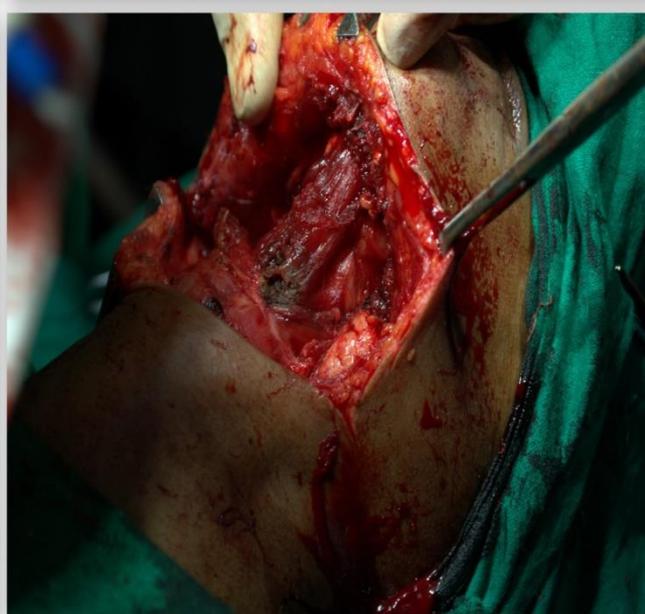

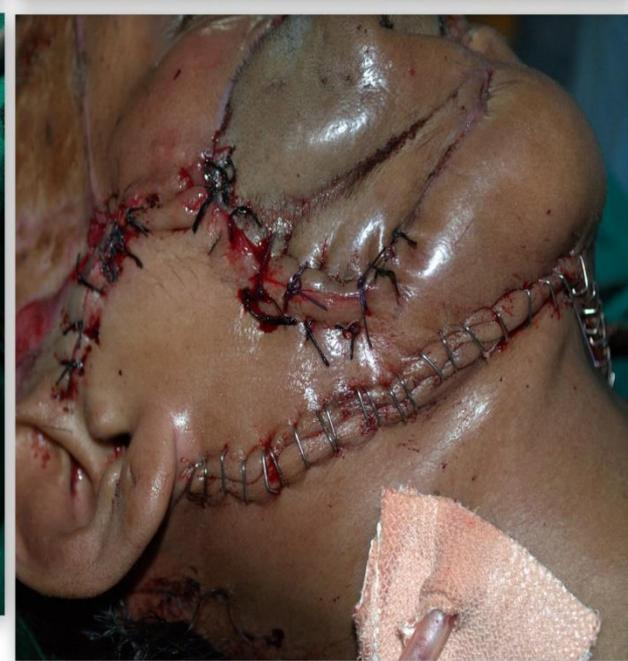

Date: 15/07/2015 Age: 44 years

Madhuben Talpada (159281)
Selective Neck Dissection & Forehead
Flap Cutting

TUMOUR Resection



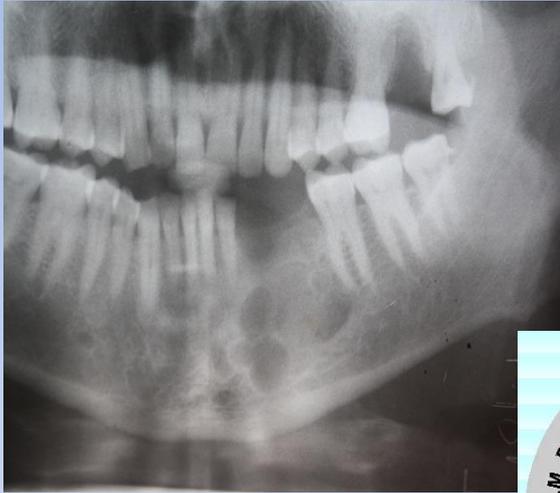

OPG showing multilocular radiolucency at left body region



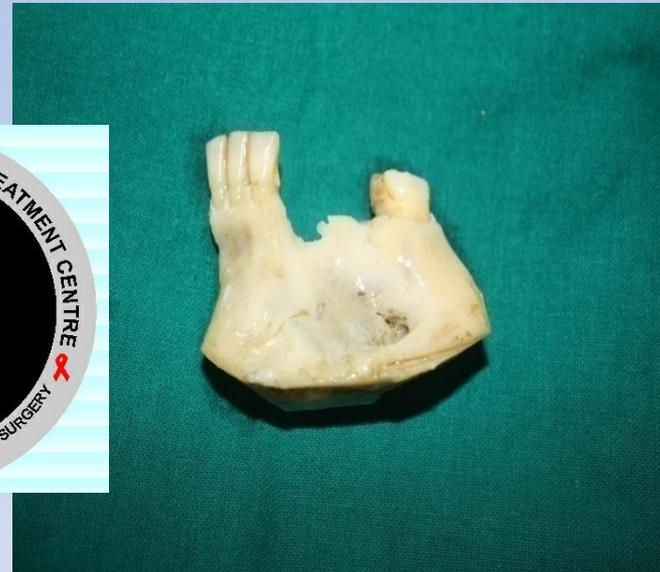

Involved lesion with part of the mandible excised

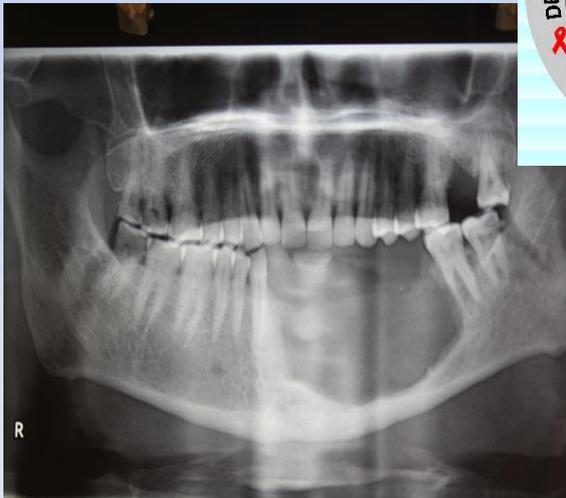

Postoperative OPG



Pratap Jadav

Carcinoma of buccal mucosa

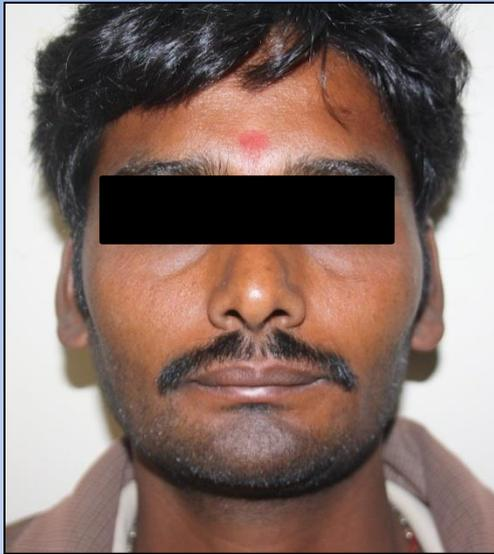

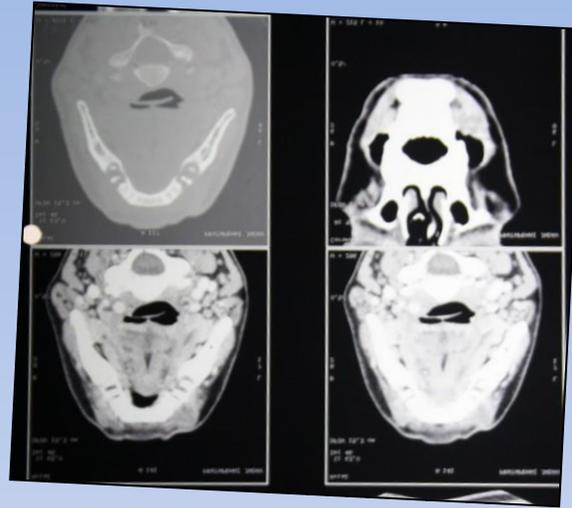

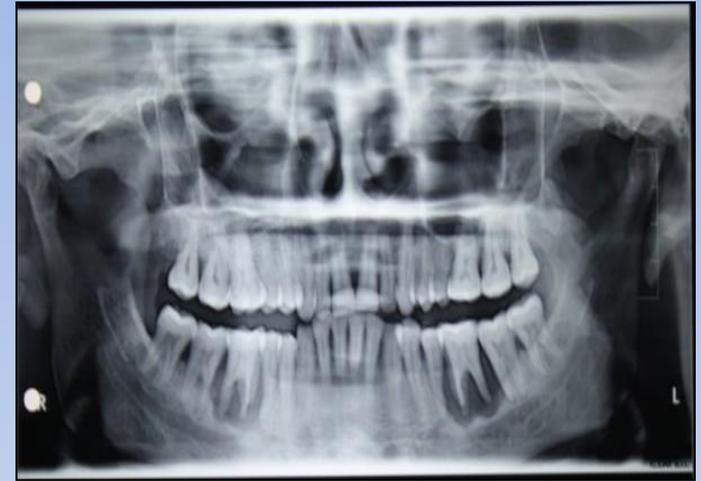

PRE- OPERATIVE PHOTOGRAPHES

O.P.G.



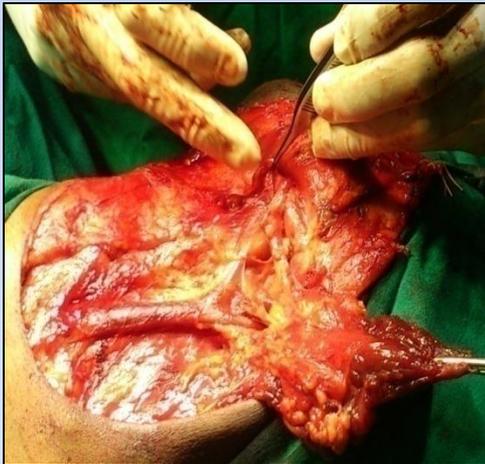

**HORIZONTAL INCISION ON
NECK AND NODAL
DISSECTION**



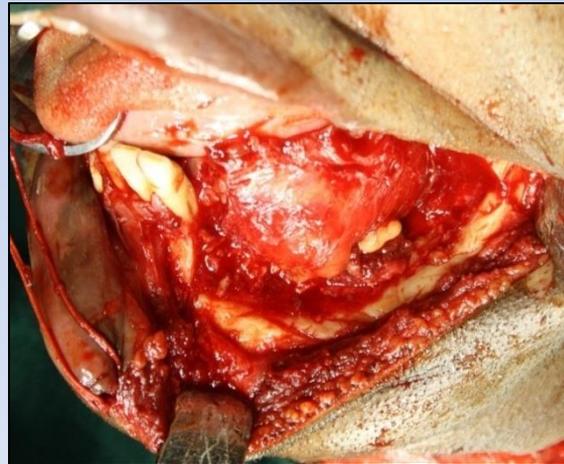

WIDE LOCAL EXCISION



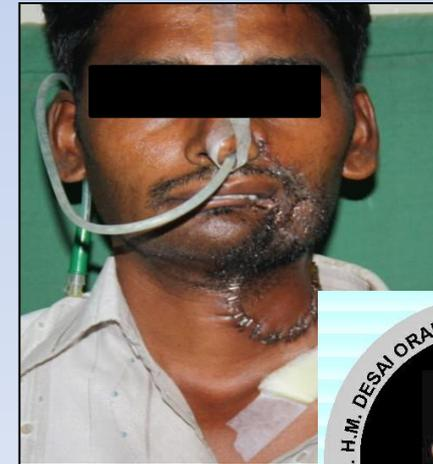

POST – OP





Dr H M Desai Oral Cancer Treatment Center

Department of Oral and Maxillofacial Surgery

Faculty of Dental Science

Dharmsinh Desai University, Nadiad-380071

Oral Submucous Fibrosis



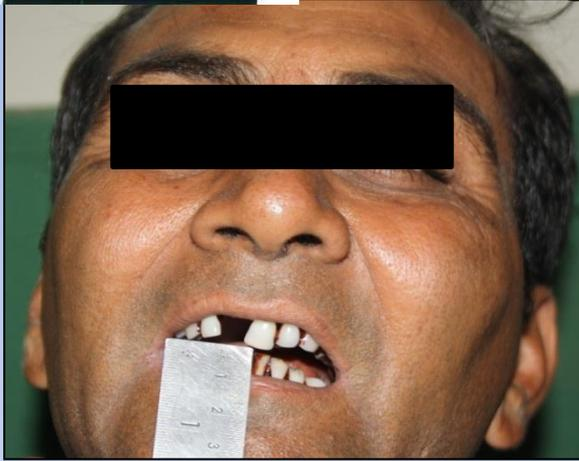

**Extra oral view pre-op
mouth opening**



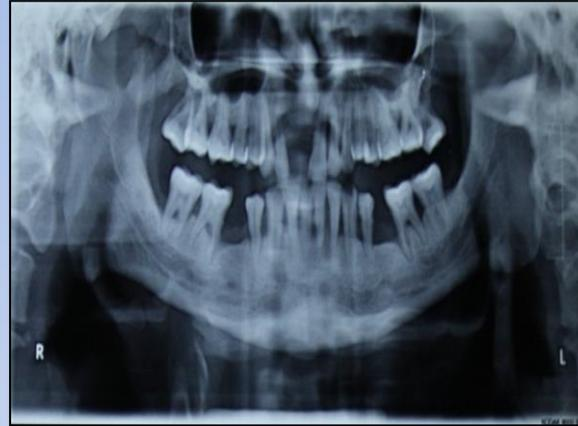

Pre - Operative O.P.G.



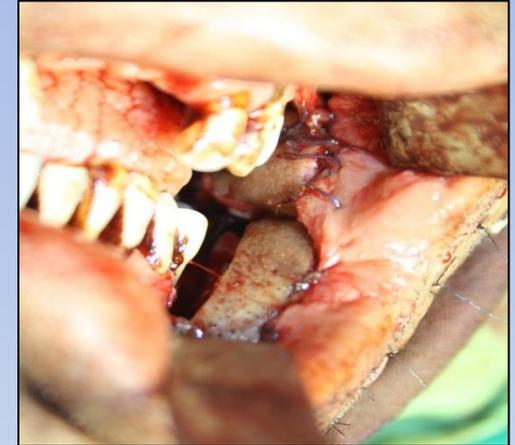

Nasolabial flap Placed



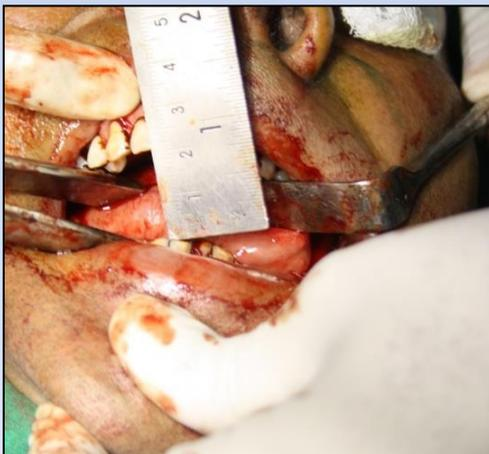

Intra-op mouth opening



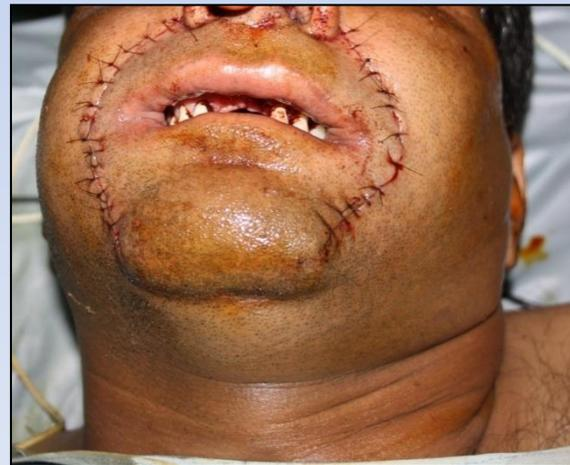

Extra oral suturing



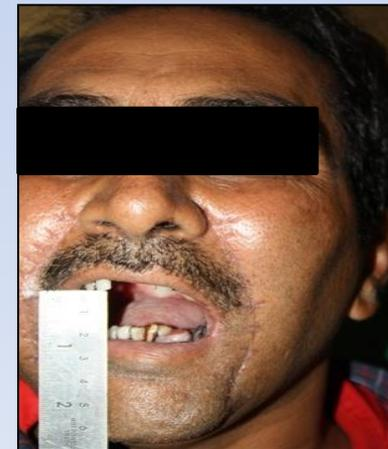

Post op mouth opening



Dr H M Desai Oral Cancer Treatment Center
Department of Oral and Maxillofacial Surgery
Faculty of Dental Science
Dharmsinh Desai University, Nadiad-380071



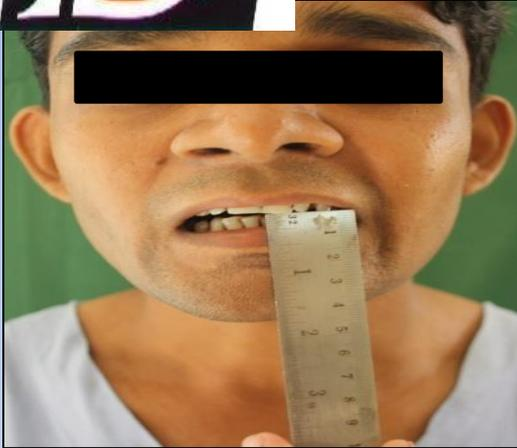

Extra oral view



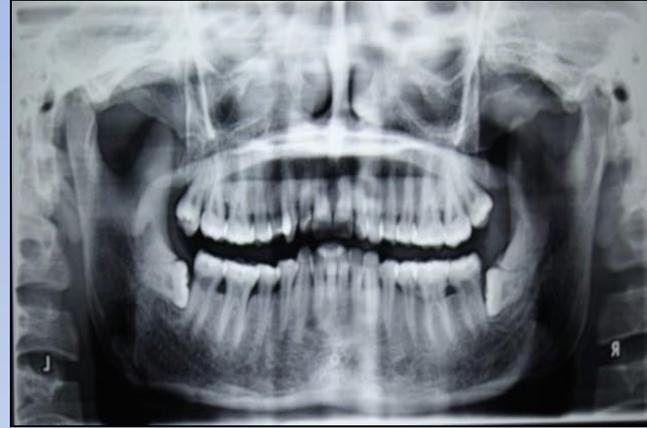

Pre - Op O.P.G



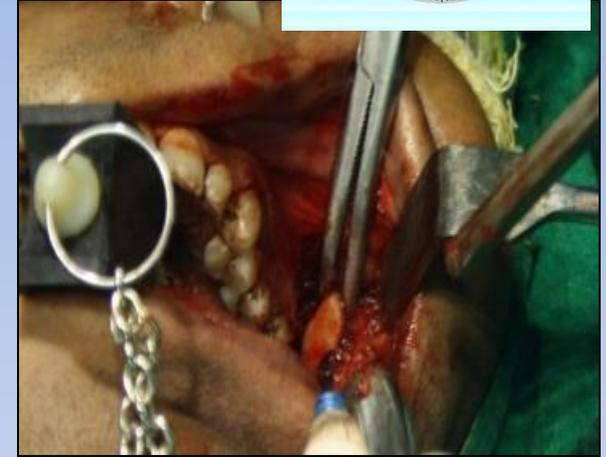

Coronoidectomy



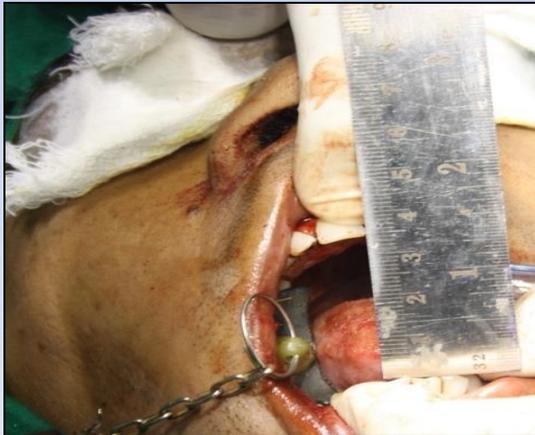

Intra - Op Mouth Opening



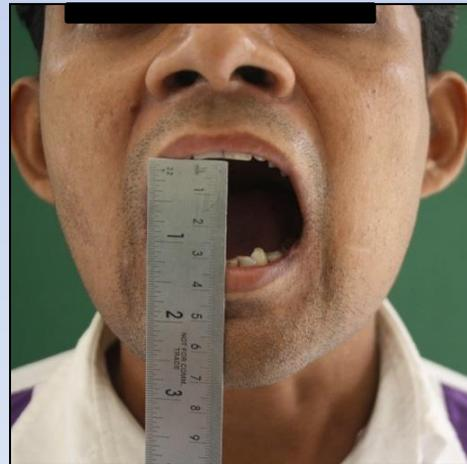

Post -Op Mouth Opening



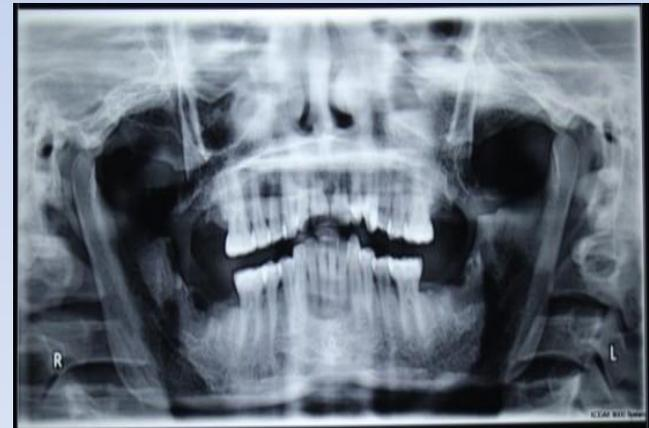

Post Op O.P.G



Dr H M Desai Oral Cancer Treatment Center
Department of Oral and Maxillofacial Surgery
Faculty of Dental Science
Dharmsinh Desai University, Nadiad-380071



Oral Submucous Fibrosis



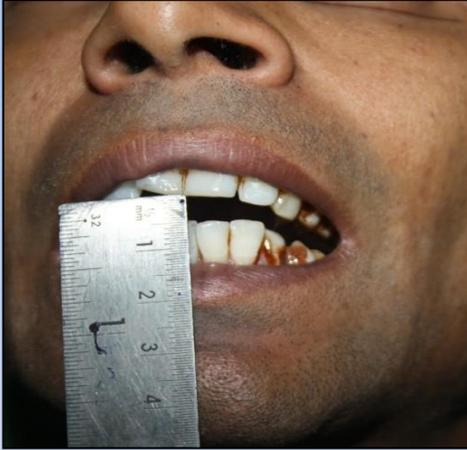

Extra oral view



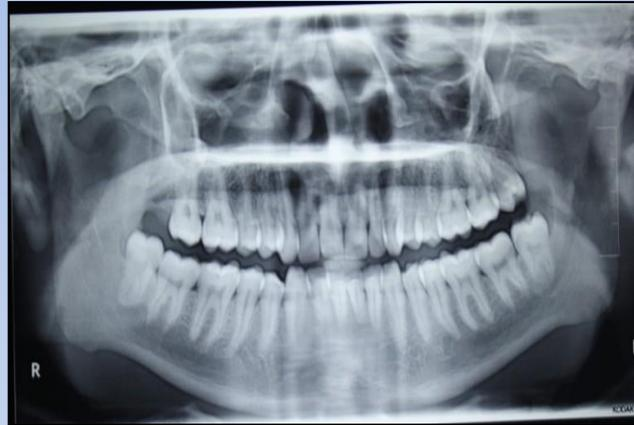

Pre - Op O.P.G.



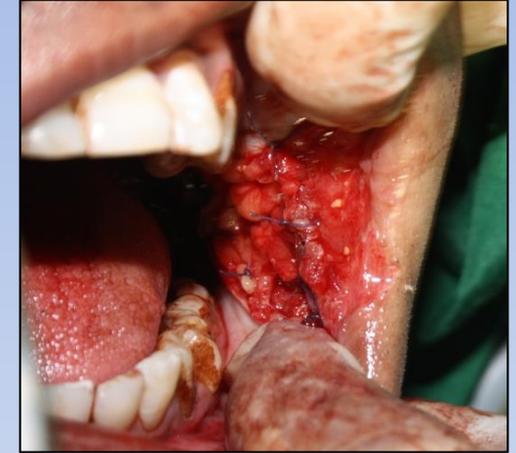

Buccal Fat Pad Graft Placed



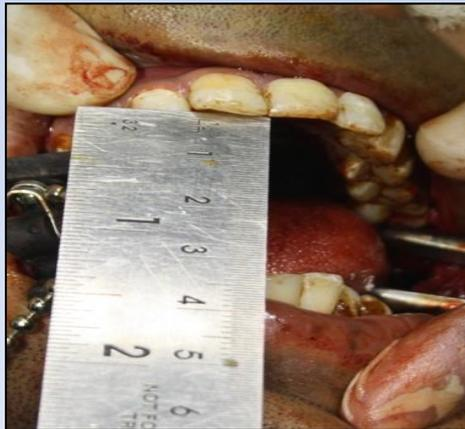

Intra op mouth opening

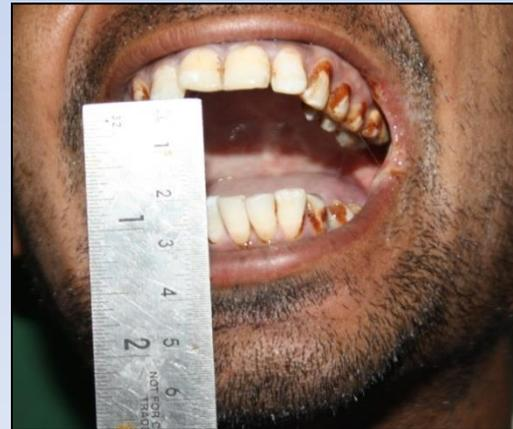

Post op mouth opening

Some Recent Cases Done and Planned



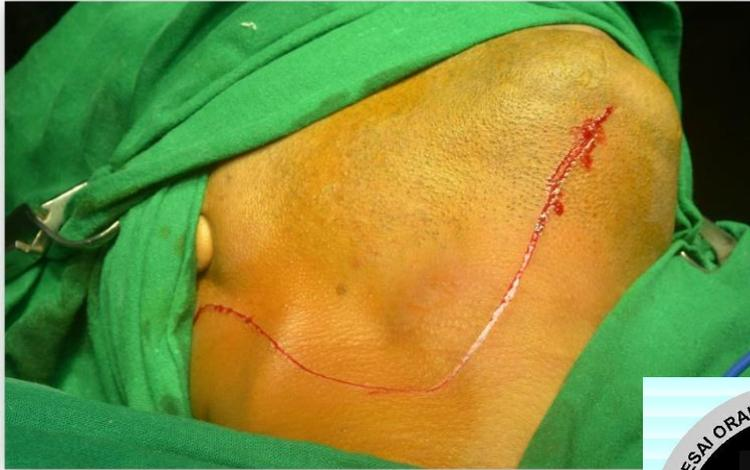

Incision for MND2



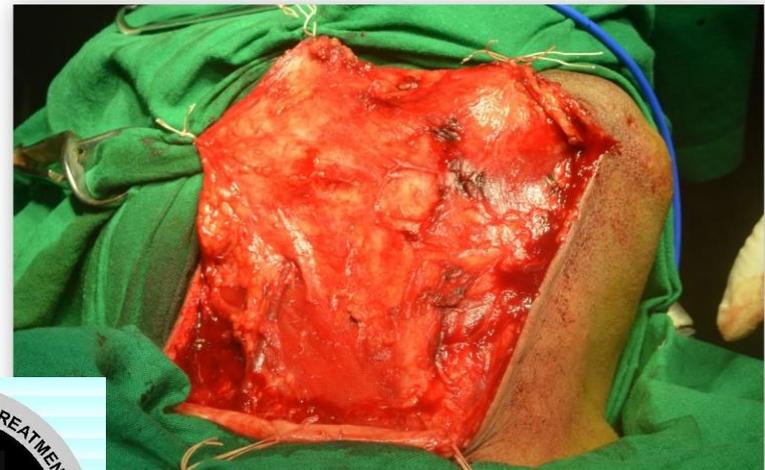

Flap Elevation



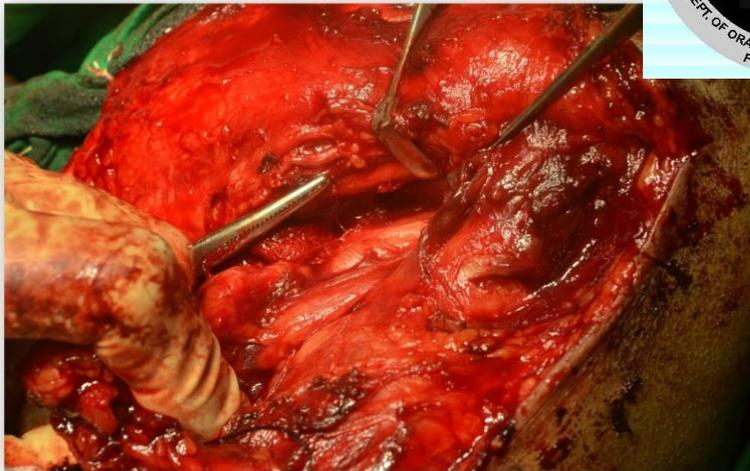

Lymph Nodes Excised



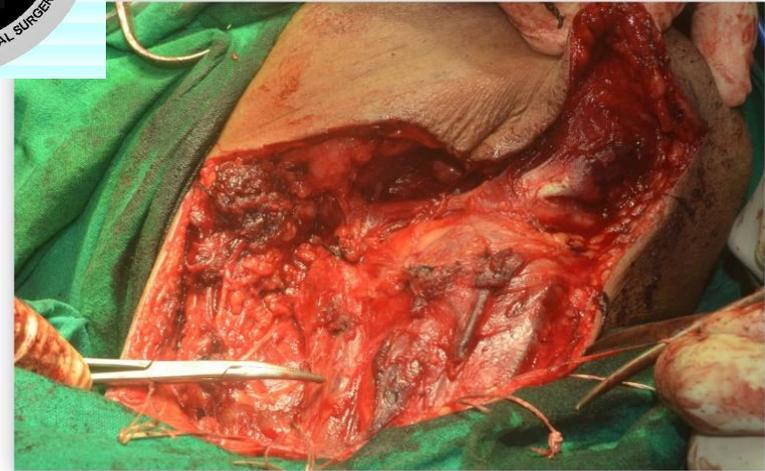

After MND2



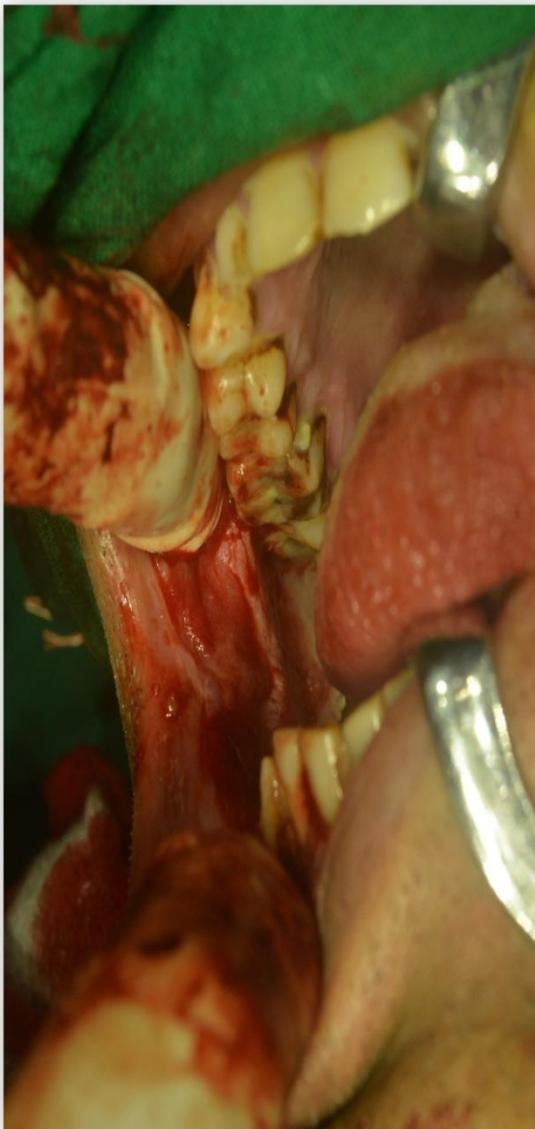

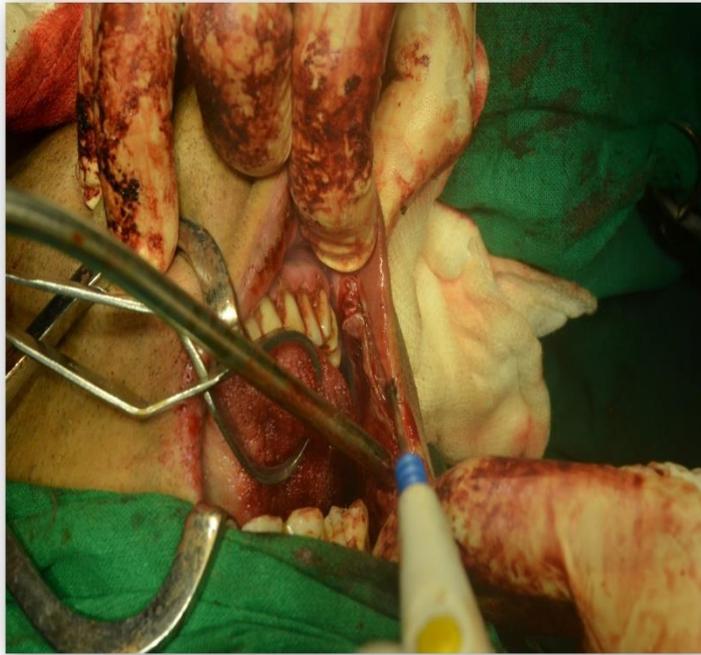

Carcinoma of buccal mucosa
treated with
wide local excision
and modified neck dissection²



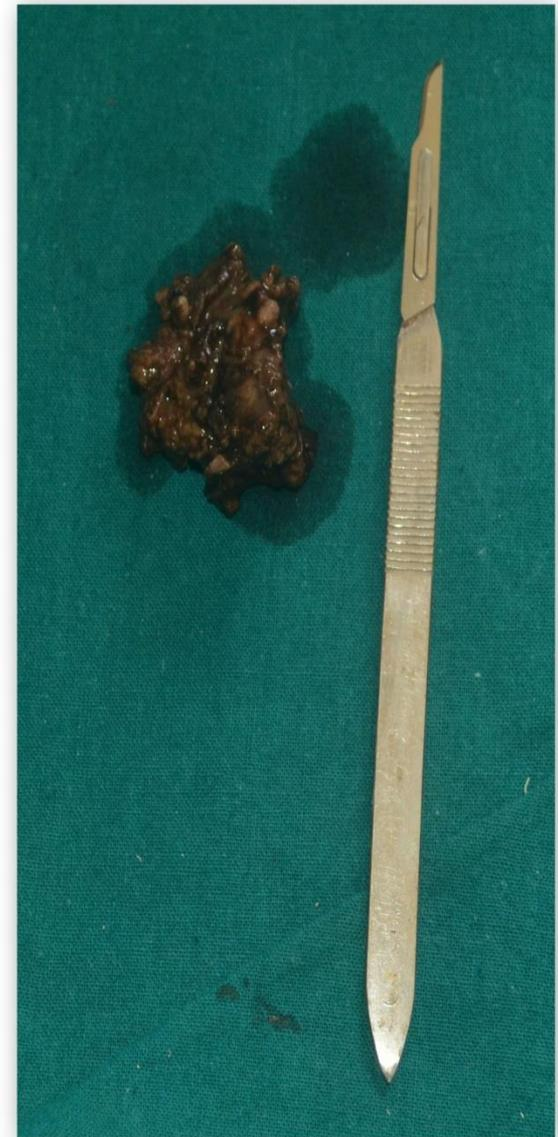

Dr H M Desai Oral Cancer Treatment Center
Department of Oral and Maxillofacial Surgery
Faculty of Dental Science
Dharmsinh Desai University, Nadiad-380071



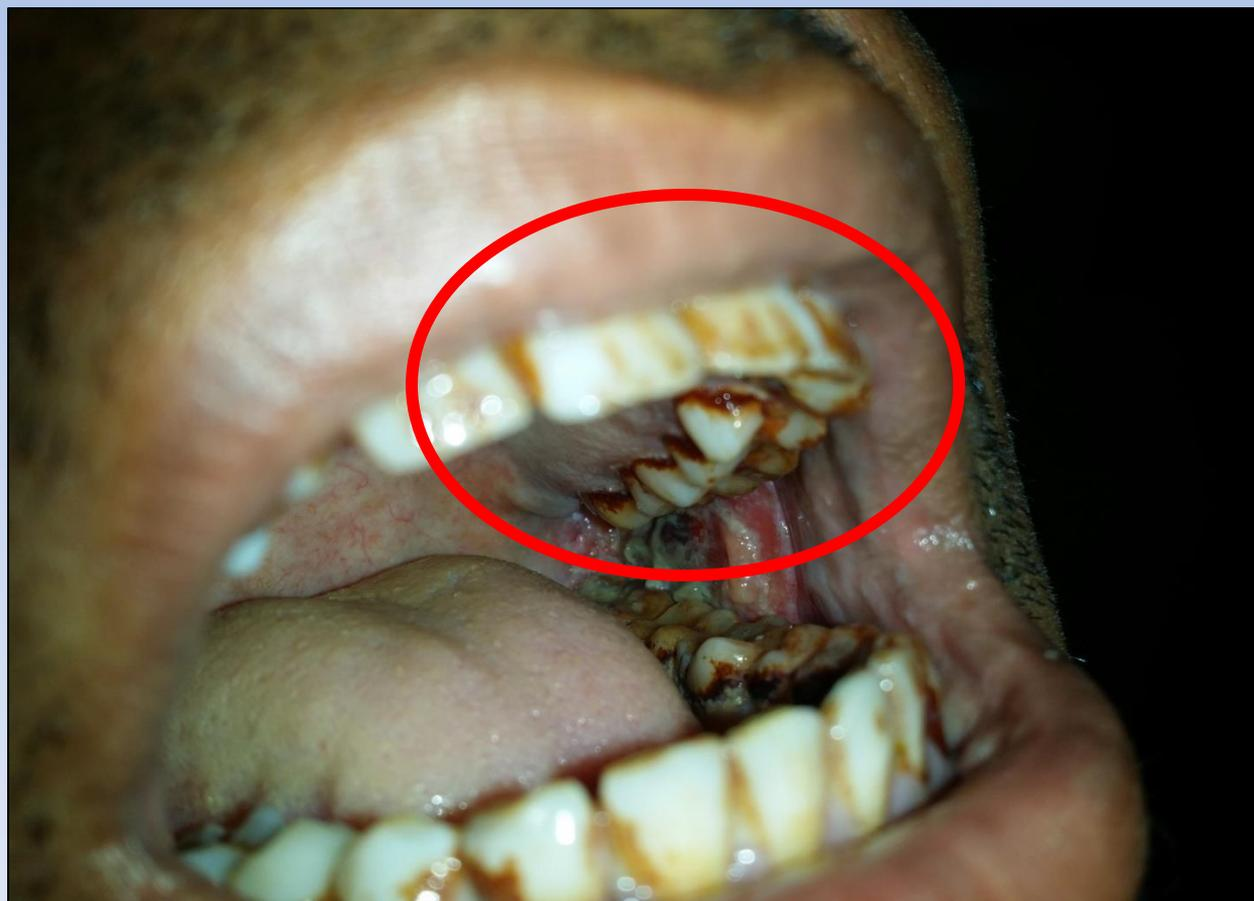

Mr. Hasmukh Patel carcinoma of FOM







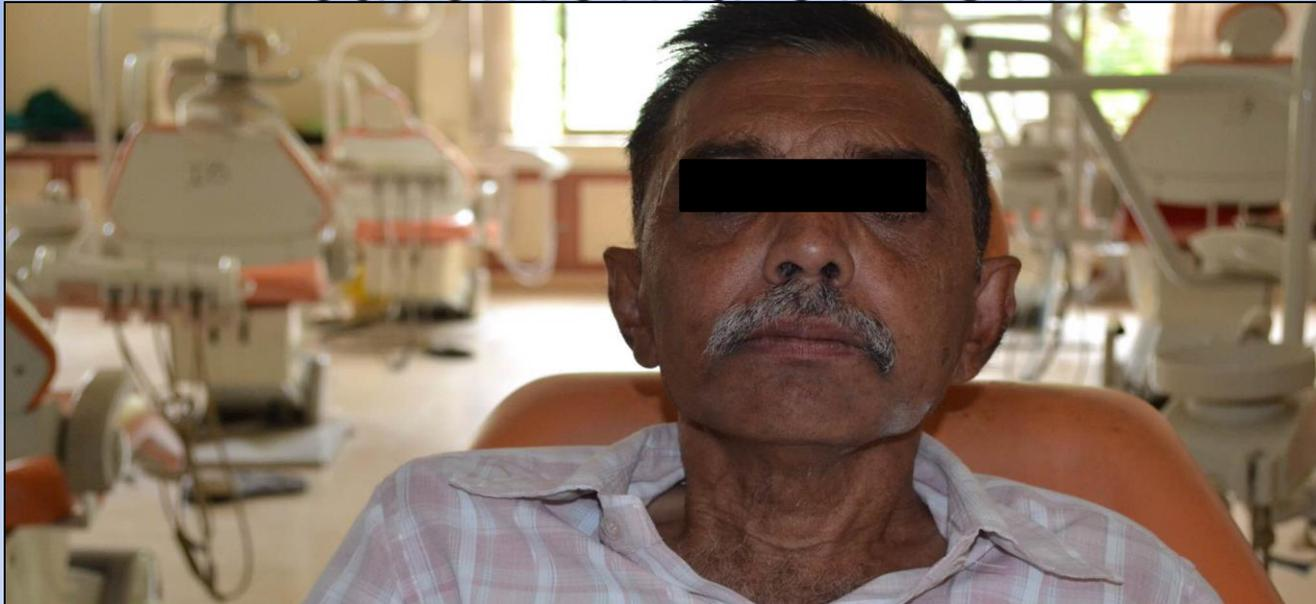

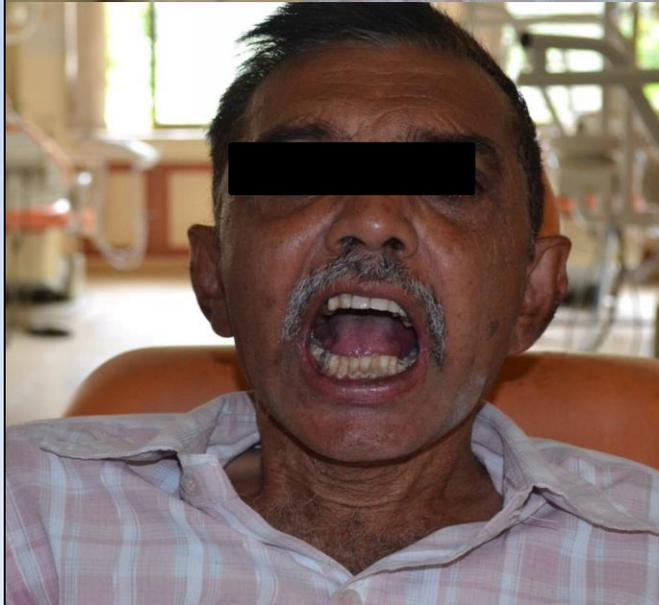

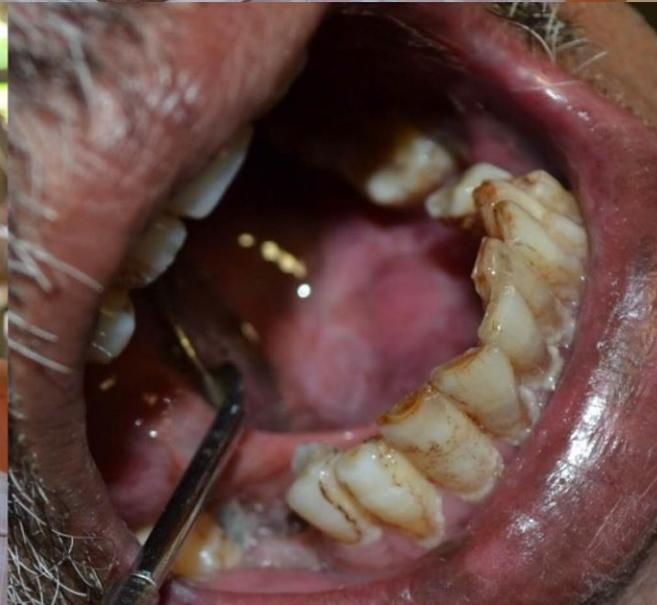

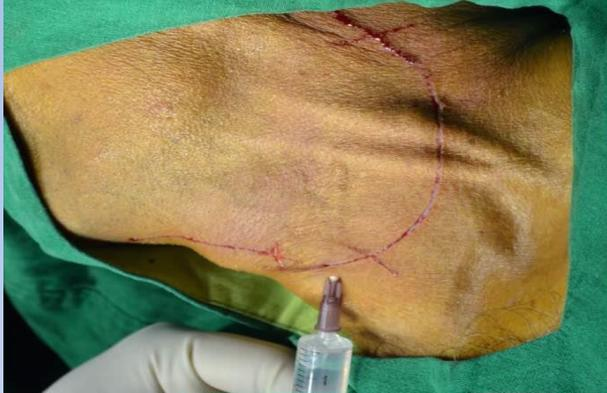

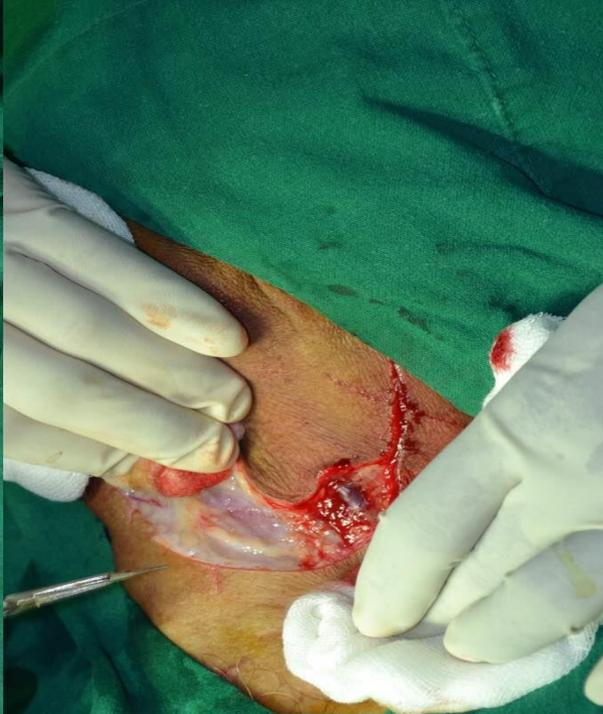

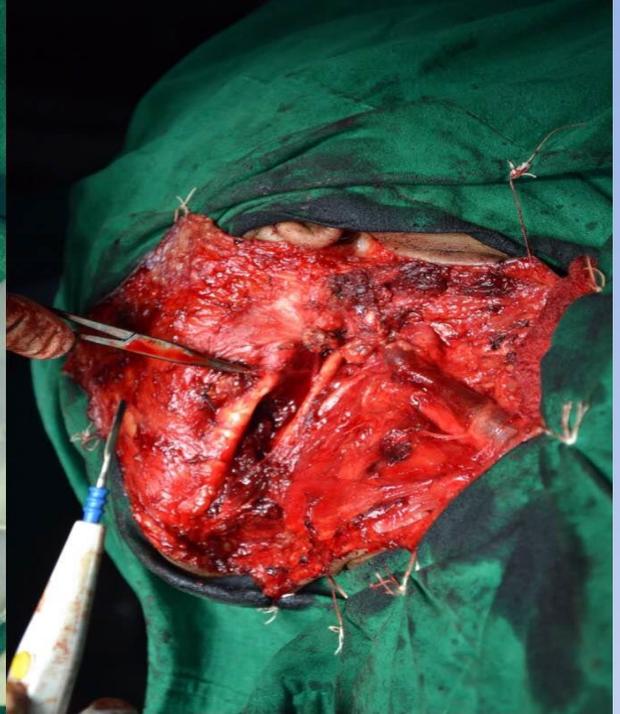

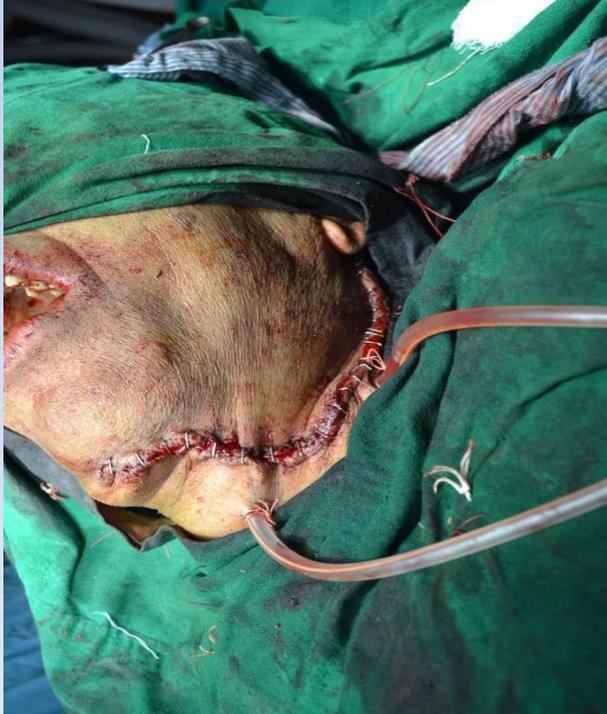

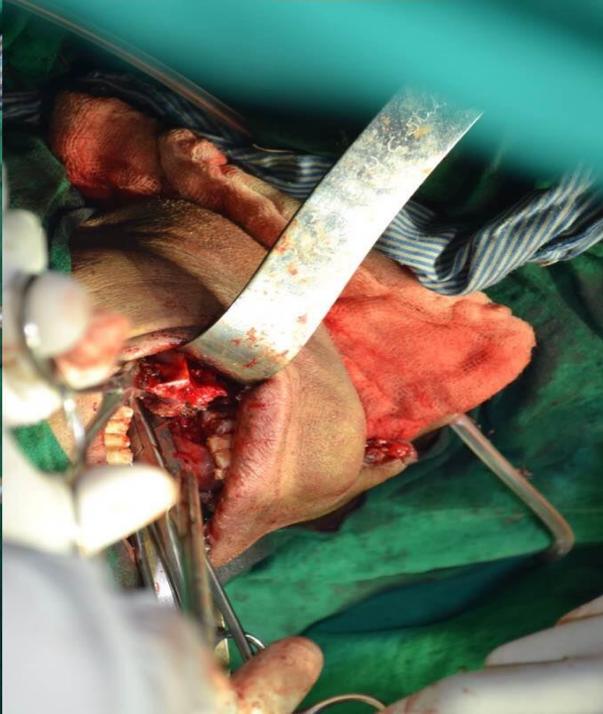

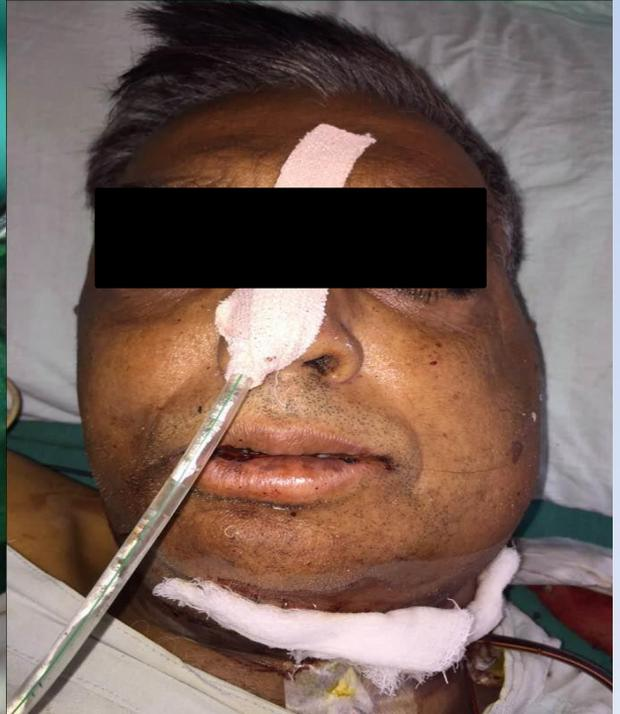

Dr H M Desai Oral Cancer Treatment Center
Department of Oral and Maxillofacial Surgery
Faculty of Dental Science
Dharmsinh Desai University, Nadiad-380071



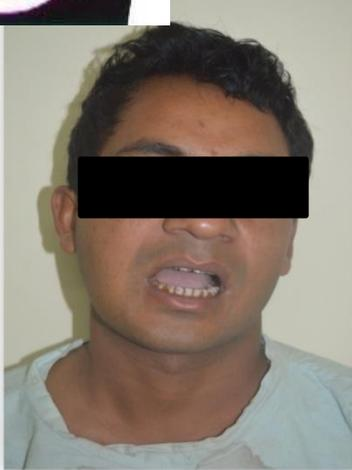

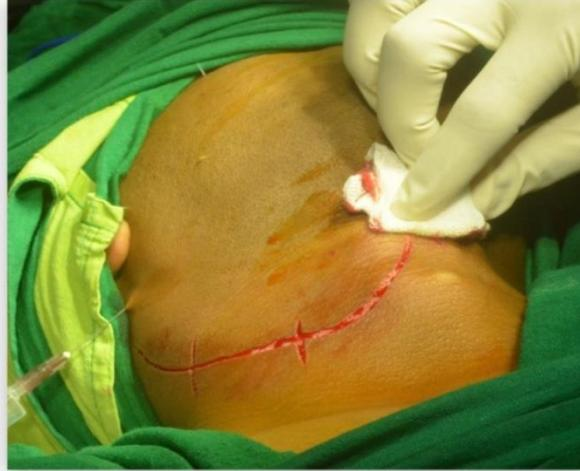

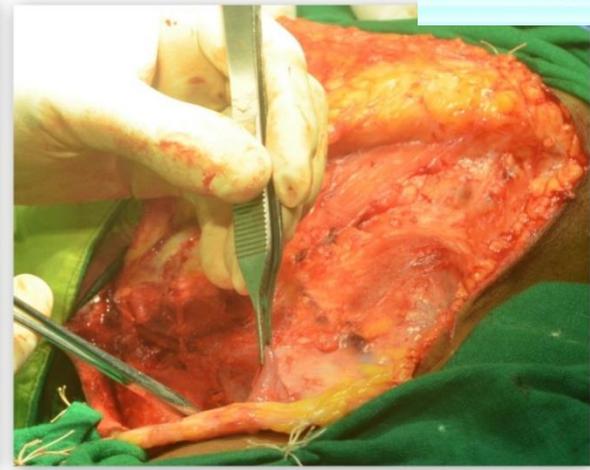

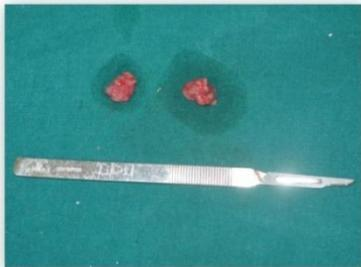

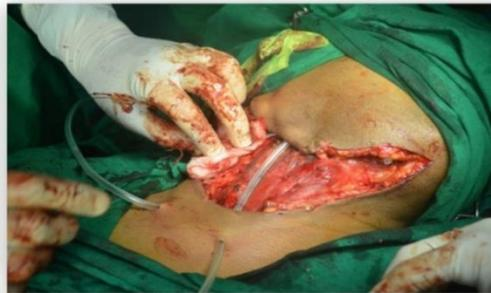

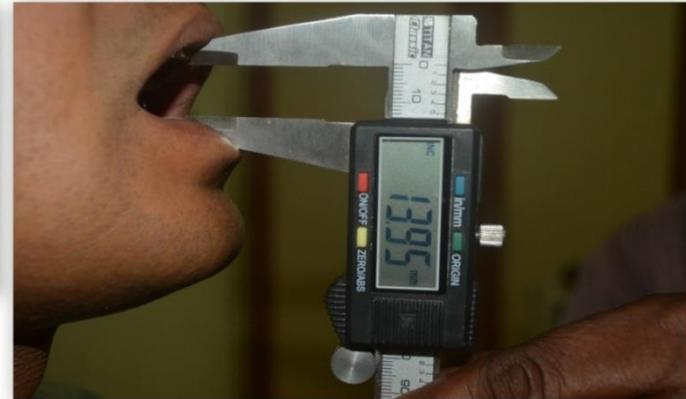

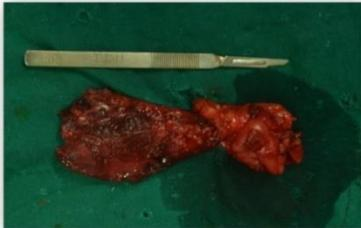

Mr. Paresh Zala

**Carcinoma of
Buccal Mucosa**



Department of Oral and Maxillofacial Surgery
Dr H M Desai Oral Cancer Treatment Center
Faculty of Dental Science
Dharm Singh Desai University, Nadiad-380071
Mr. Imtiaz Malek Age: 38 yrs





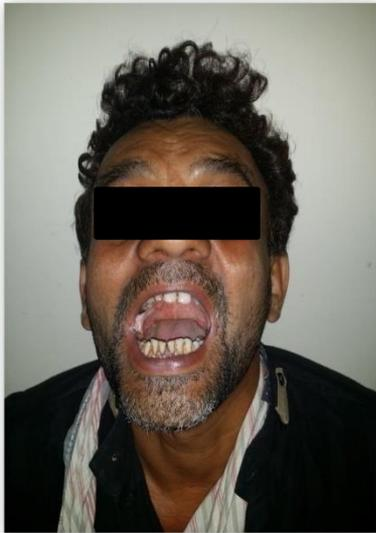

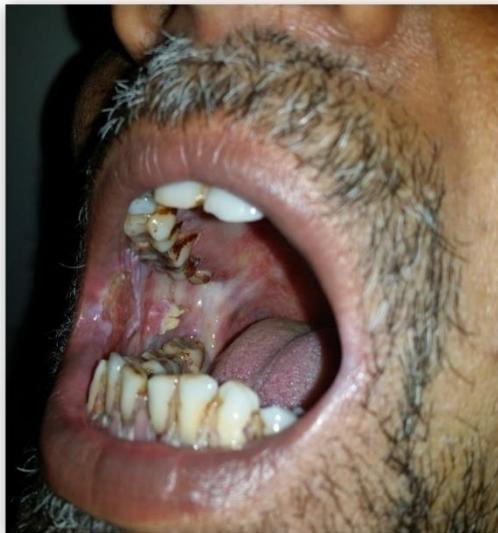

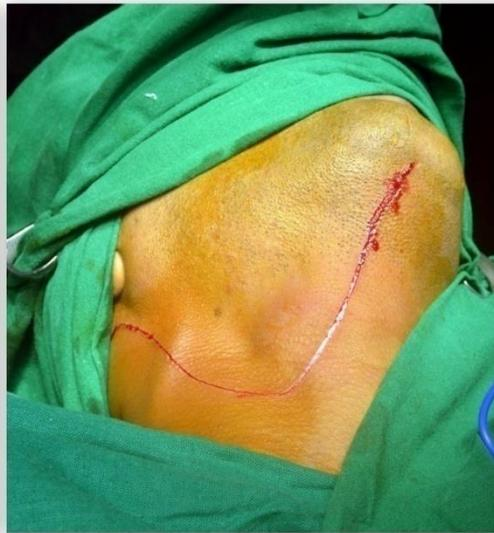

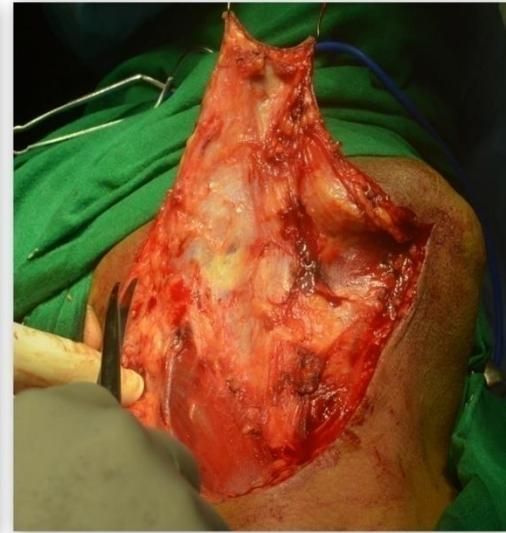

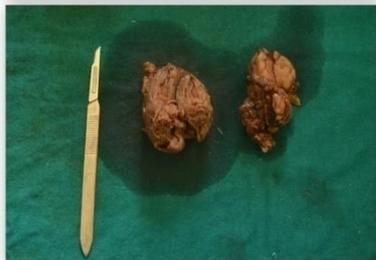

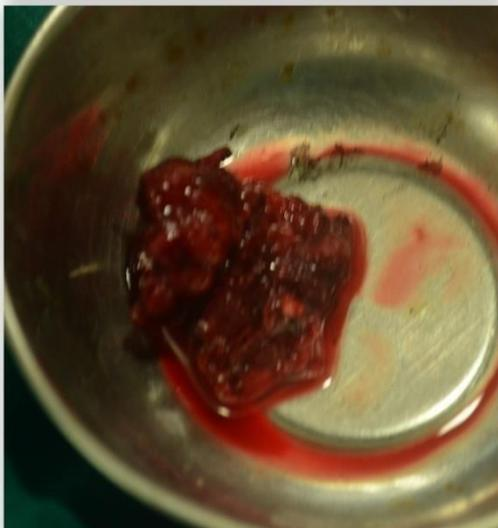

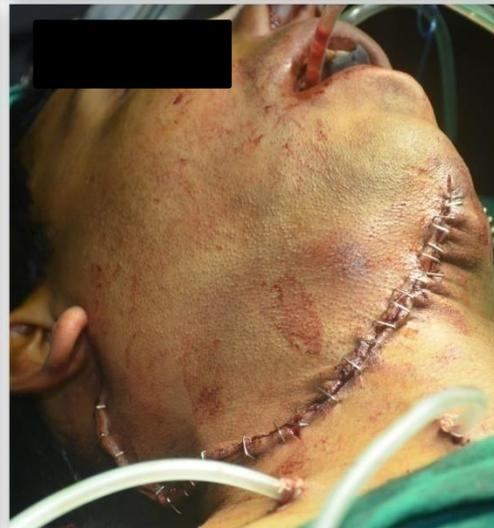

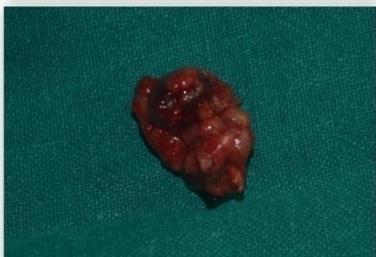

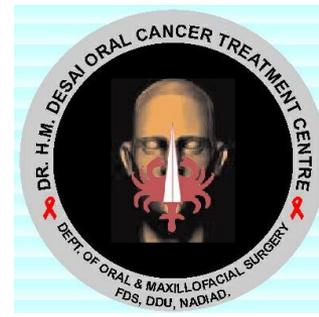

Dr H M Desai Oral Cancer Treatment Center
Department of Oral and Maxillofacial Surgery
Faculty of Dental Science
Dharm Singh Desai University, Nadiad-380071



177618- Narendra Purabiya

Ca of Right buccal mucosa



PRE-OPERATIVE
PHOTOGRAPH



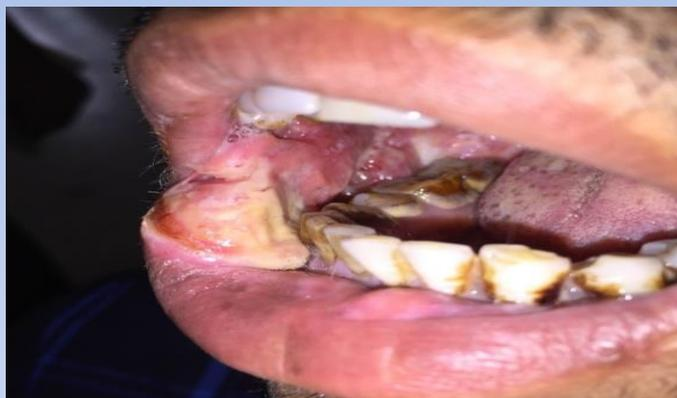

INTRA-ORAL
PHOTOGRAPH



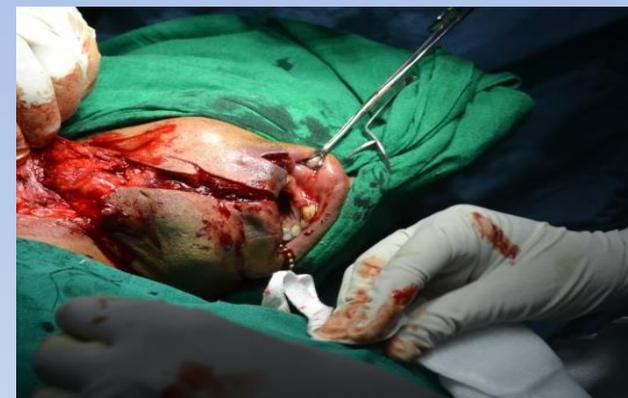

LESION EXCISED



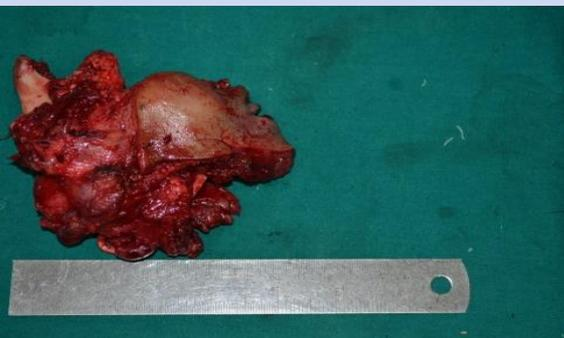

SPECIMEN
REMOVED



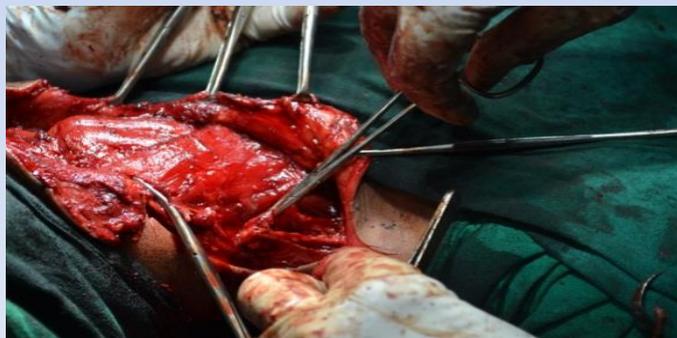

NECK DISSECTION



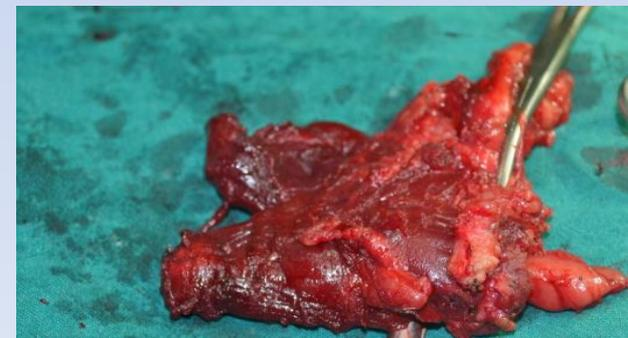

LYMPHNODES
REMOVED



Dr H M Desai Oral Cancer Treatment Center
Department of Oral and Maxillofacial Surgery
Faculty of Dental Science
Dharmsinh Desai University, Nadiad-380071



177618 - Narendra Purabiya

Reconstruction using PMMC flap



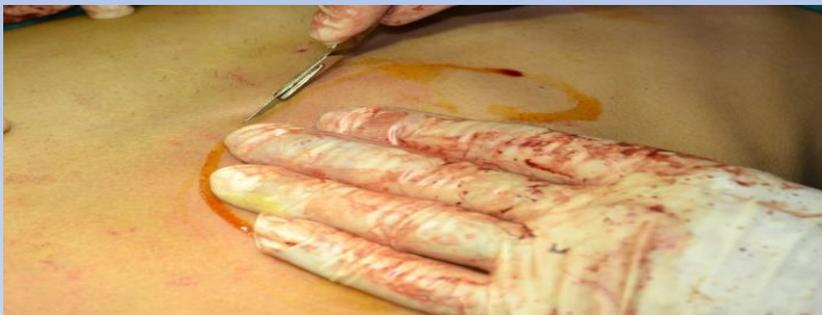

INCISION FOR PMMC FLAP



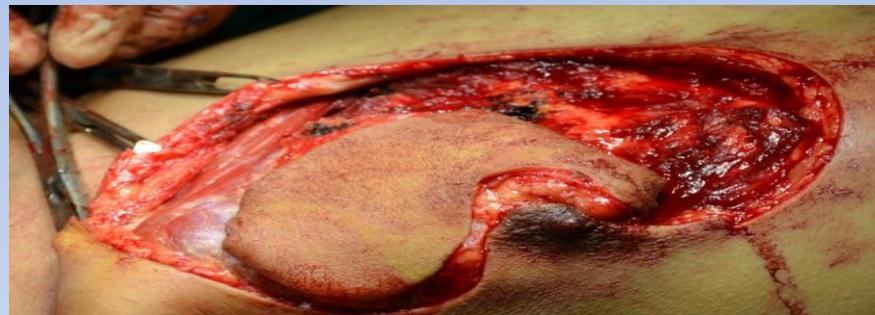

PMMC FLAP ELEVATED



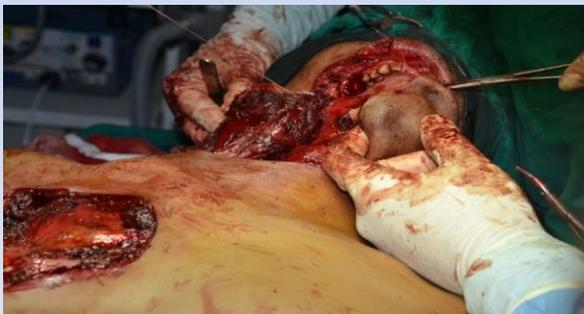

PMMC FLAP



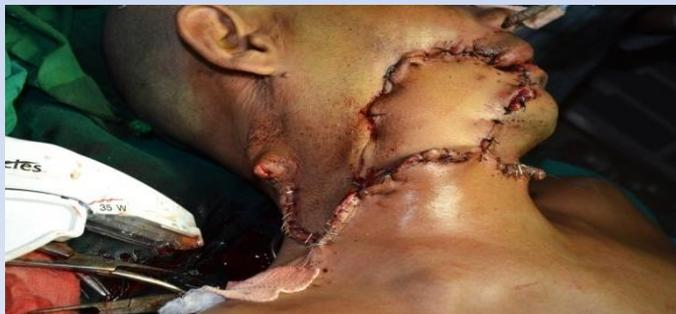

SUTURES TAKEN



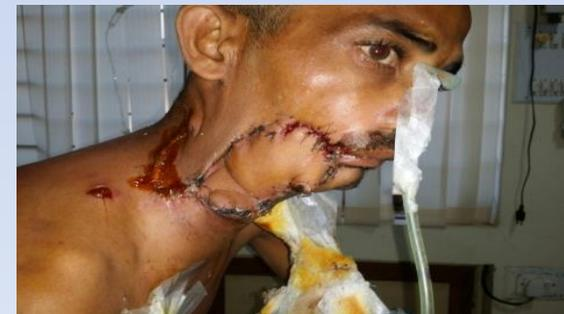

POST-OPERATIVE



Dr H M Desai Oral Cancer Treatment Center
Department of Oral and Maxillofacial Surgery
Faculty of Dental Science
Dharmsinh Desai University, Nadiad-380071



Jash Valand



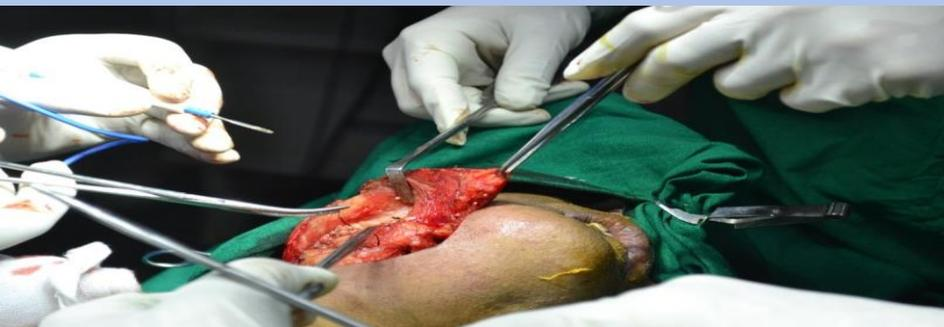

Operating on the site of lesion



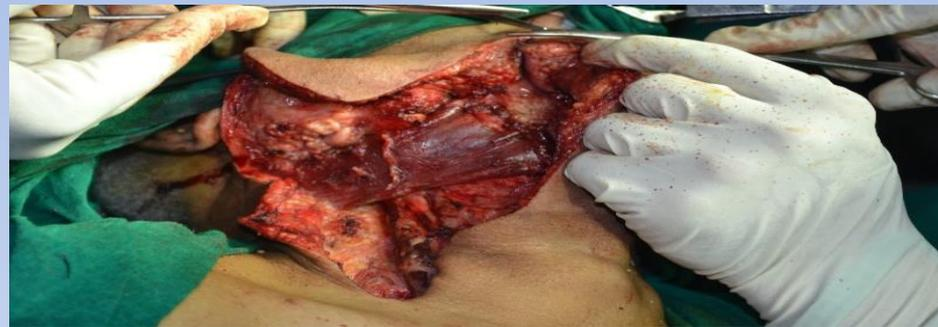

SCM flap taken



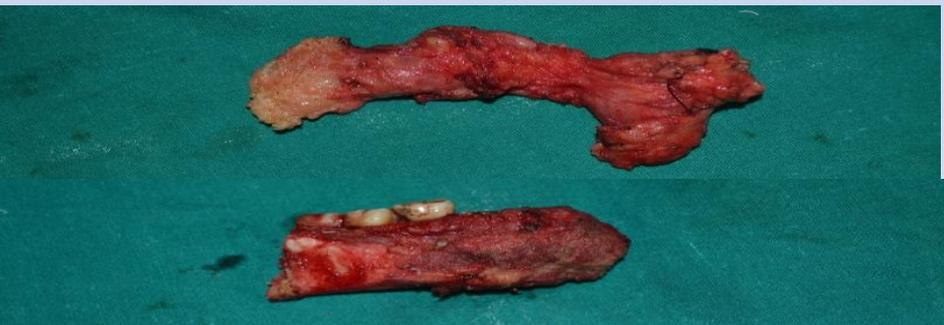

Segmental resection of mandible
Along with infected tissues



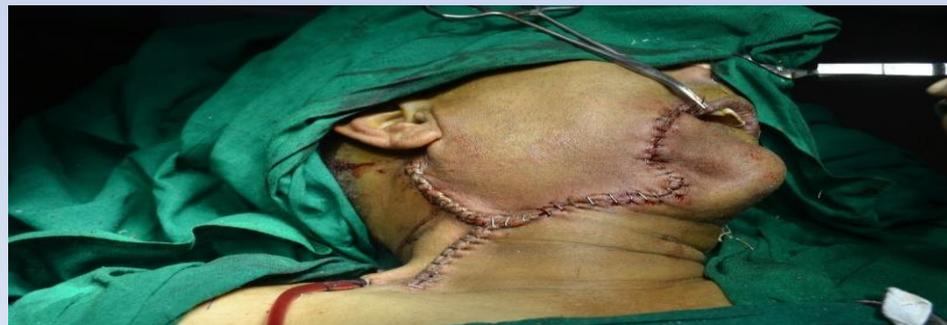

Closure using staples done



Dr H M Desai Oral Cancer Treatment Center
Department of Oral and Maxillofacial Surgery
Faculty of Dental Science
Dharm Singh Desai University, Nadiad-380071



Nandkishor Trivedi



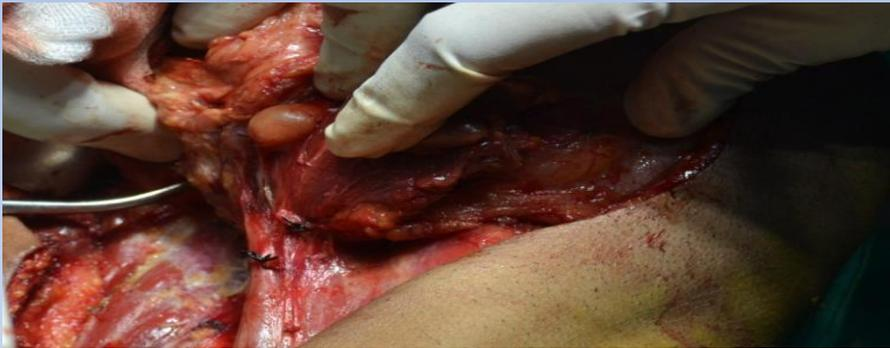

Radical neck dissection done



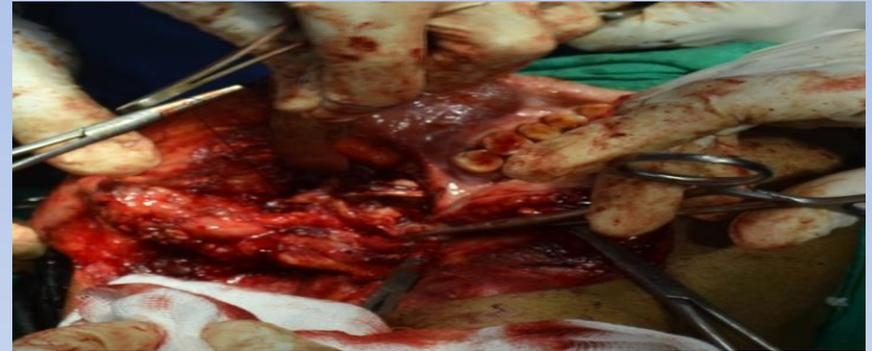

Hemimandibulectomy done



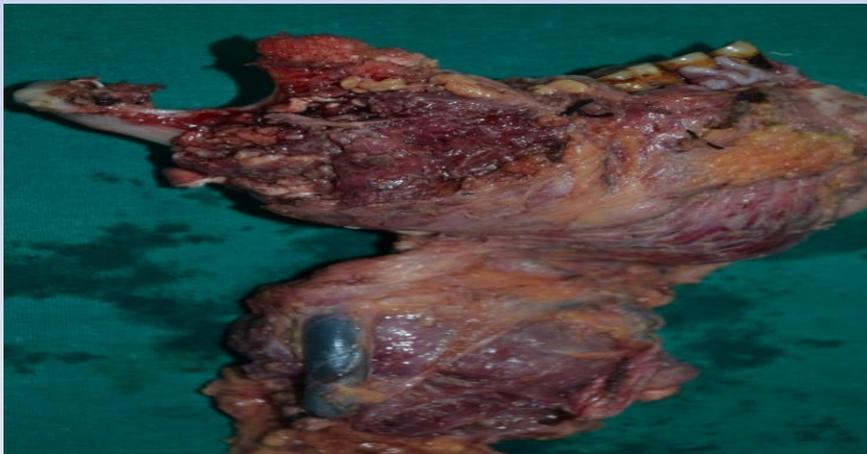

Specimen removed



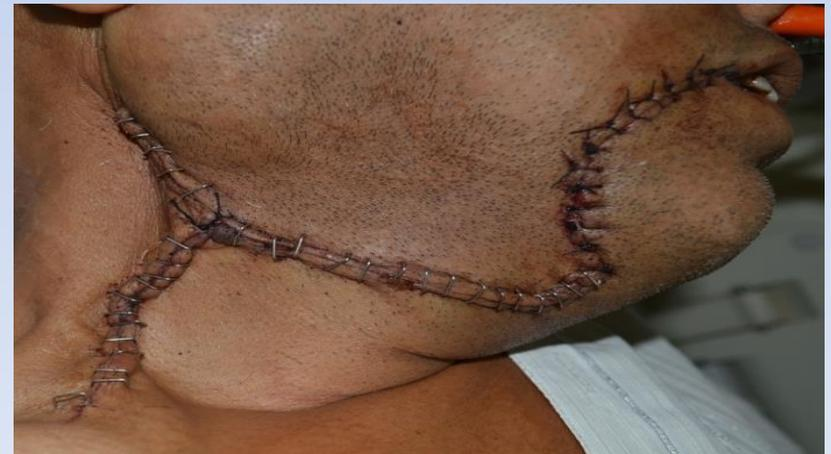

Sutures taken



Dr H M Desai Oral Cancer Treatment Center
Department of Oral and Maxillofacial Surgery
Faculty of Dental Science
Dharmsinh Desai University, Nadiad-380071



FOLLOW UP



FACIAL PROFILE



FACIAL PROFILE With Normal
Mouth Opening



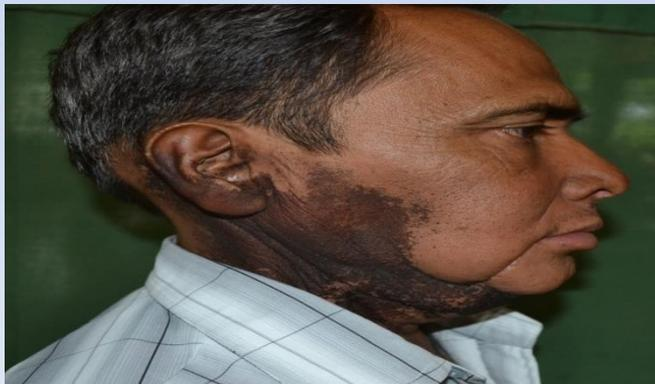

RIGHT LATERAL PROFILE



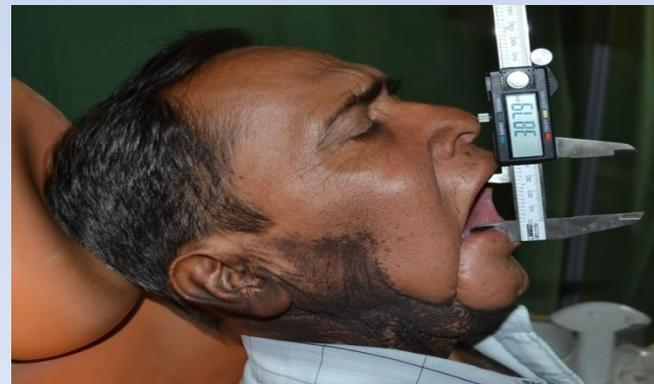

MOUTH OPENING 38.79mm



Dr H M Desai Oral Cancer Treatment Center
Department of Oral and Maxillofacial Surgery
Faculty of Dental Science
Dharmsinh Desai University, Nadiad-380071



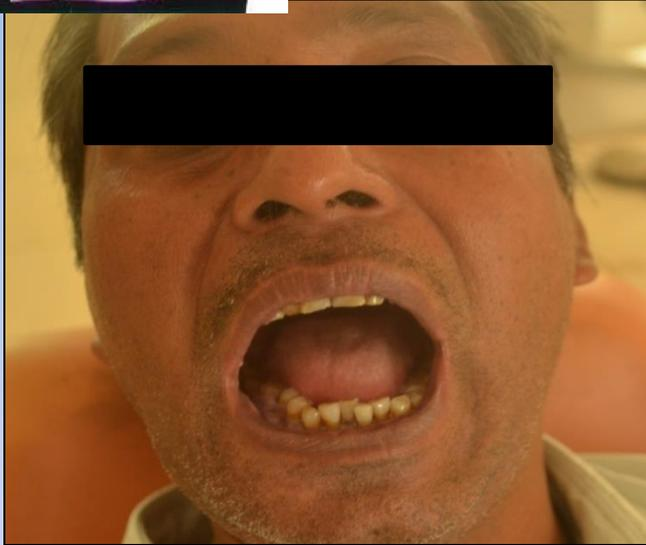

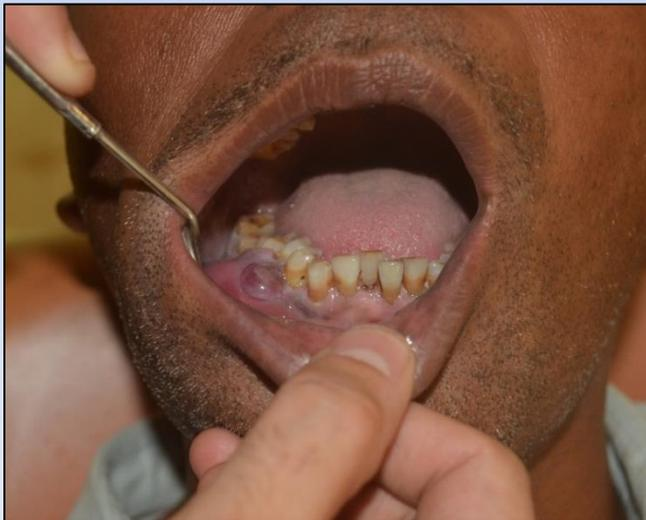

Mr. Kanu Mistry Age:
55yrs
Case Of Ameloblastoma





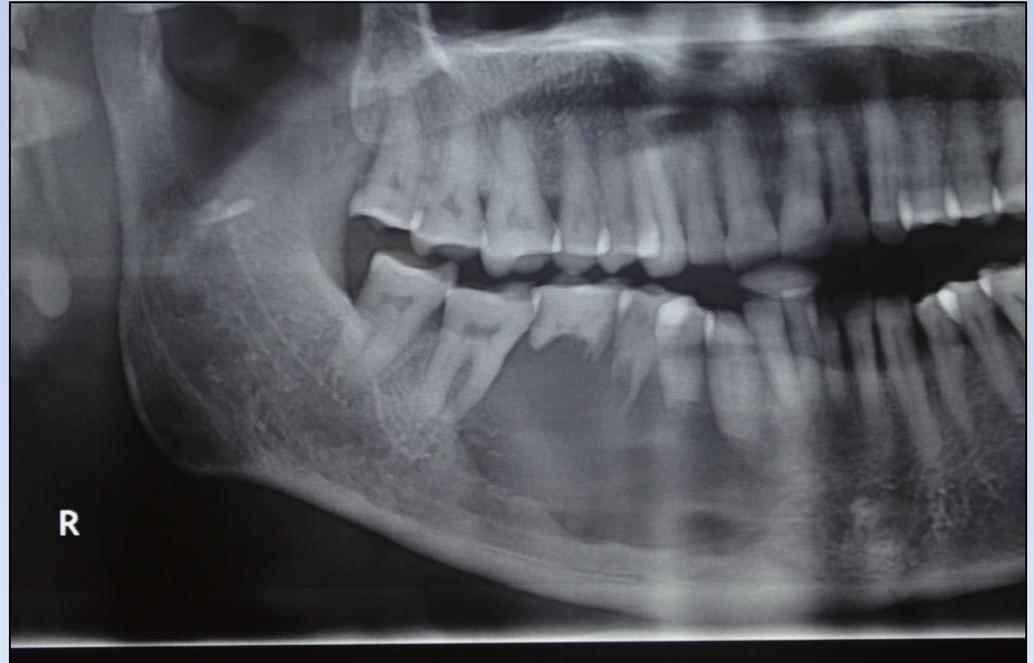

Dr H M Desai Oral Cancer Treatment Center
Department of Oral and Maxillofacial Surgery
Faculty of Dental Science
Dharmsinh Desai University, Nadiad-380071



Carcinoma of Left Lower Alveolus extending upto ITF

